

Peste de Petits Ruminants



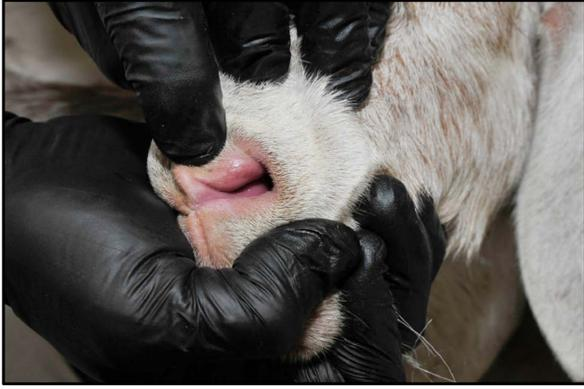

Goat, muzzle. Reddening of nasal mucosa



Goat, head. Serous nasal discharge



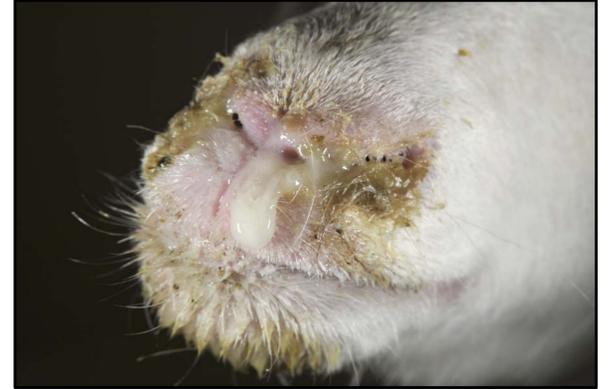

Goat, muzzle. Mucopurulent nasal discharge with crusting at edges of nares



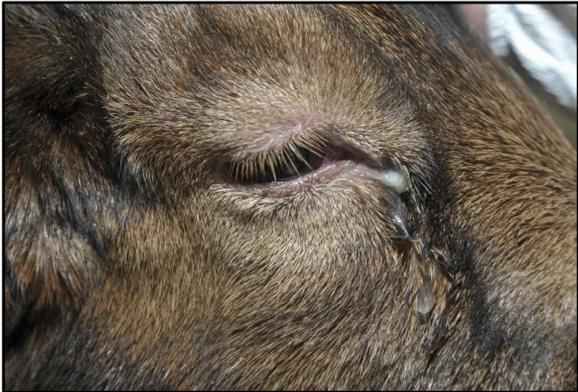

Goat, head. Purulent ocular discharge.



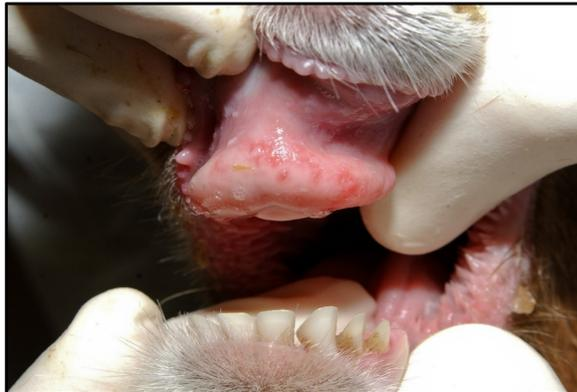

Goat, mouth. Dental pad with multifocal hyperemia and erosions.



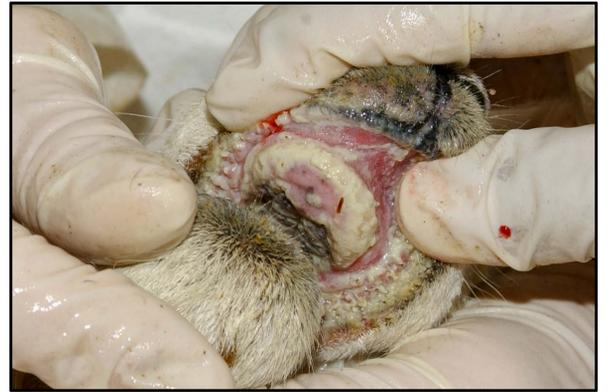

Goat, mouth. Stomatitis with necrosis of buccal papillae and dental pad epithelium.



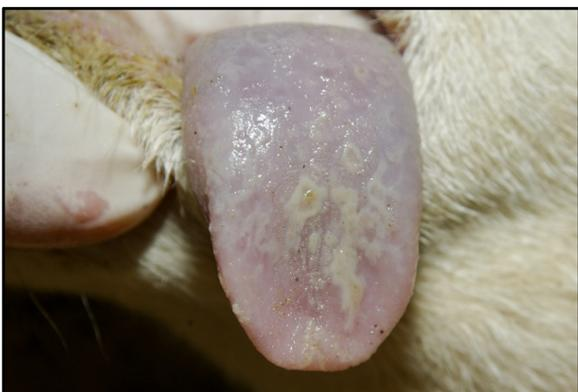

Goat, tongue. Coalescing areas of white, necrotic epithelium.



Goat, with severe watery diarrhea and staining of perianal area



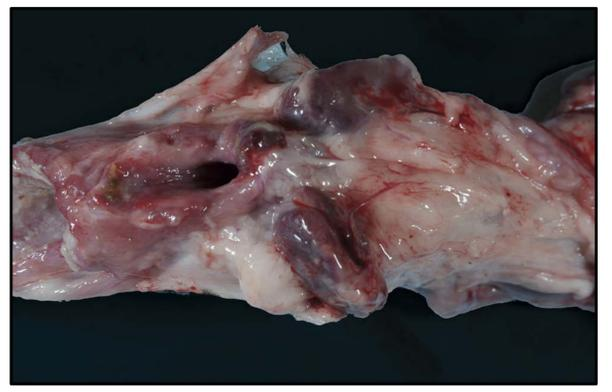

Goat, pharynx. Necrohemorrhagic tracheitis and esophagitis. Severe hemorrhage of the medial retropharyngeal lymph nodes.



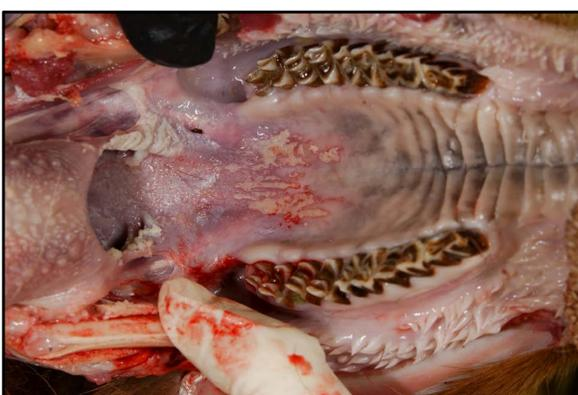

Goat, hard palate. Coalescing erosions covered with a fibrinonecrotic pseudomembrane.



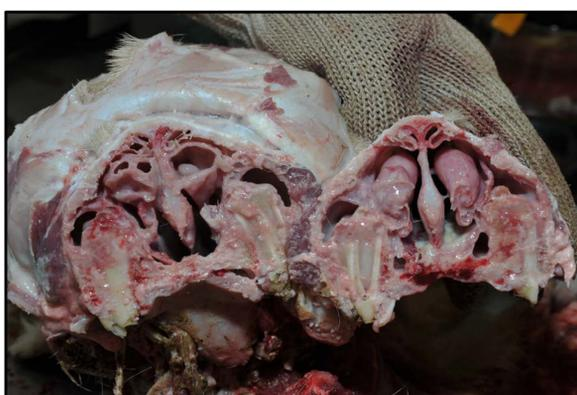

Goat, cross-section of muzzle. Mucopurulent rhinitis and sinusitis.



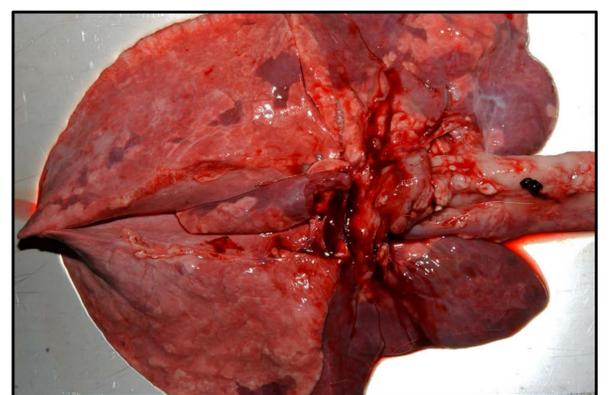

Small ruminant, lungs. Diffuse interstitial pneumonia with cranioventral atelectasis and bronchopneumonia.



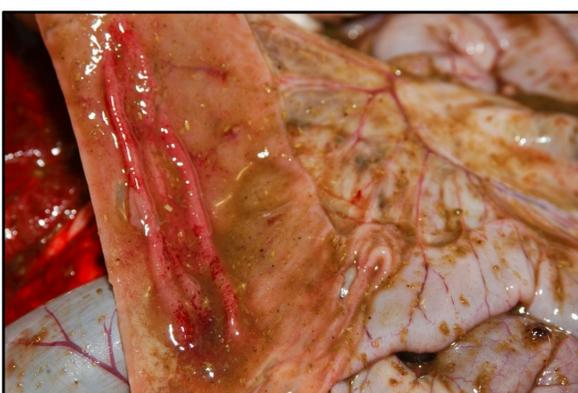

Small ruminant, small intestine. Congestion and hemorrhage of gut-associated lymphoid tissue (Peyer's patches).



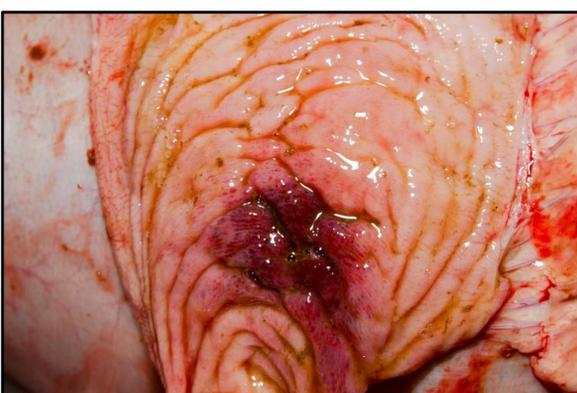

Small ruminant, abomasum. Hemorrhage and edema.



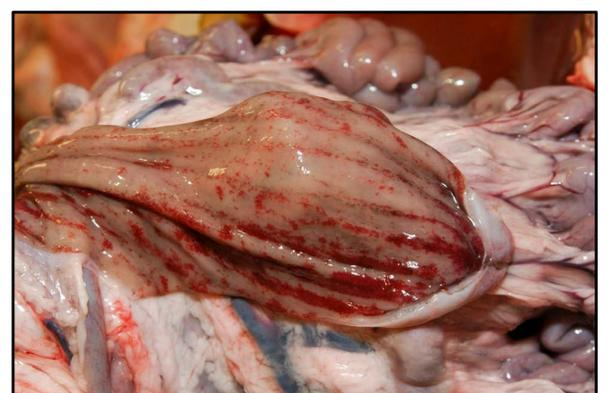

Small ruminant, colon. Congestion and hemorrhage of colon (colitis) with "zebra stripe" pattern

African Horse Sickness



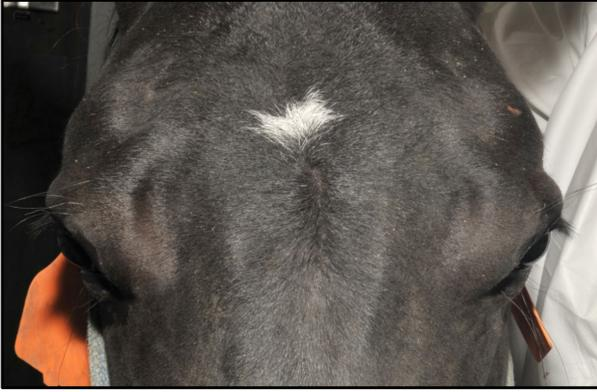

Horse, head.
Marked swelling of supraorbital fossa



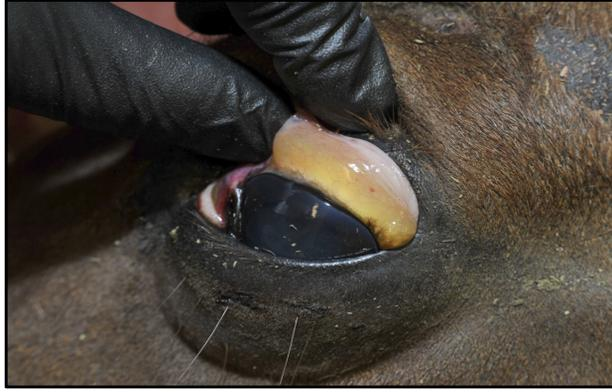

Horse, eye.
Severe edema of conjunctiva



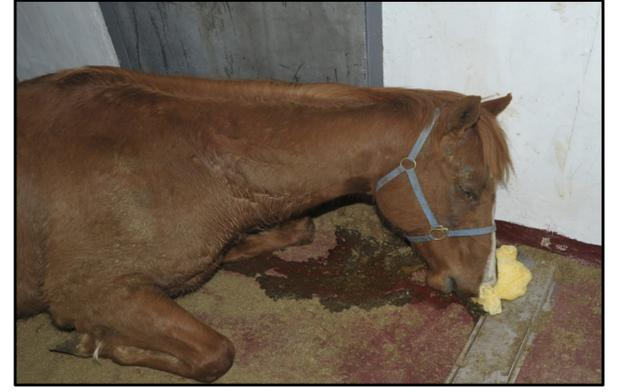

Horse, deceased in prone position, abundant white foamy nasal discharge



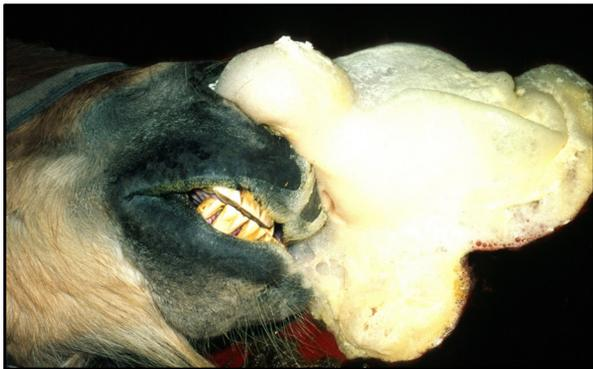

African horse sickness: Horse, Abundant white foamy nasal discharge



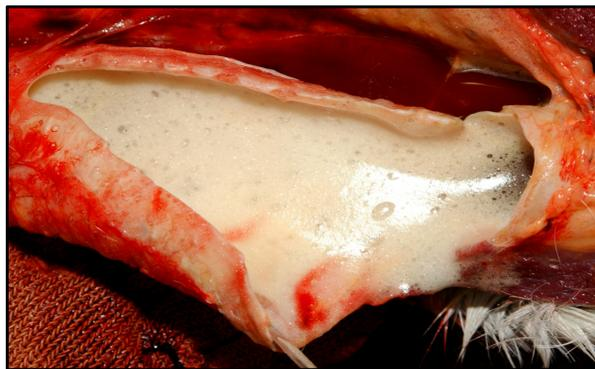

Horse, trachea. Abundant white foam in the trachea.



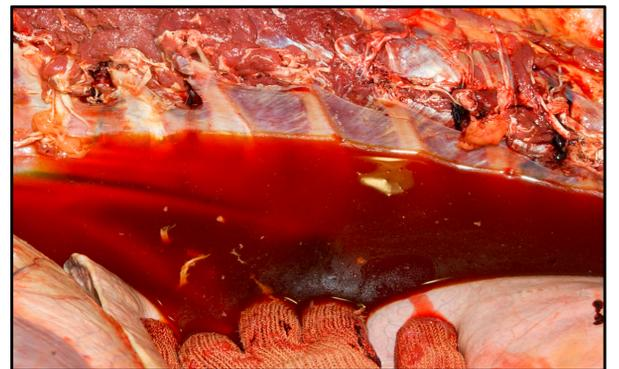

Horse, thorax. Abundant blood-tinged fluid (hydrothorax) in thoracic cavity



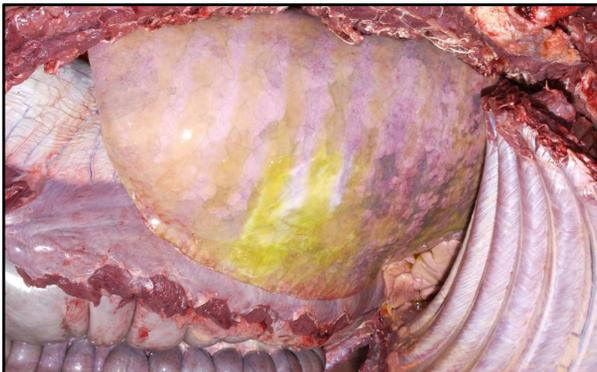

Horse, lung. Severe pulmonary edema; rib impressions and yellow transudate on the pleura



Horse, lung. Severe pulmonary edema; varying degrees of consolidation of lung parenchyma with clear demarcation of interlobular edema



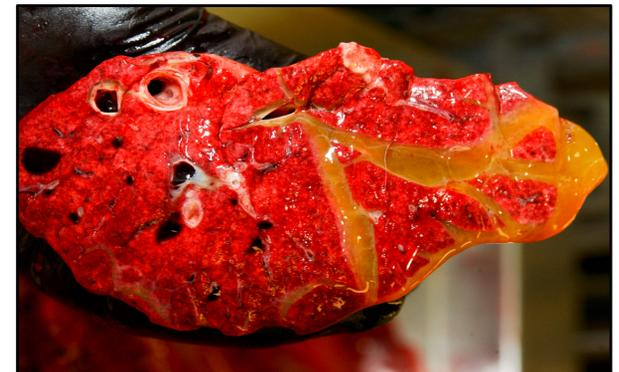

Horse, lung. Pulmonary edema with foamy fluid in bronchioles (left) and marked gelatinous interlobular edema (right)



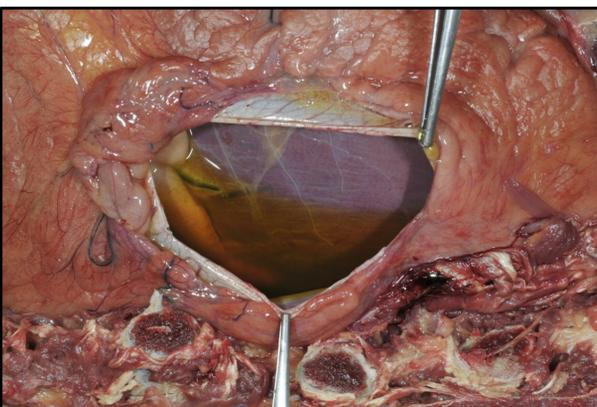

Horse, heart. Severe blood-tinged hydropericardium



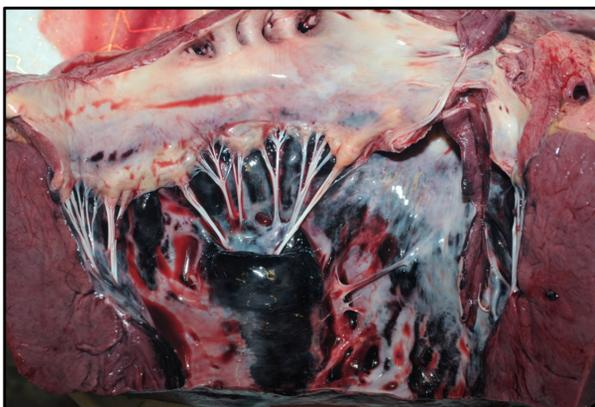

Horse, heart. Severe endocardial hemorrhages



Horse, cervical muscles. Intermuscular edema



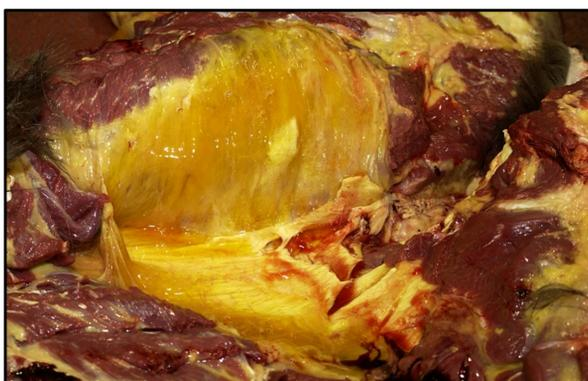

Horse, cervical muscles and ligamentum nuchae. Severe intermuscular edema



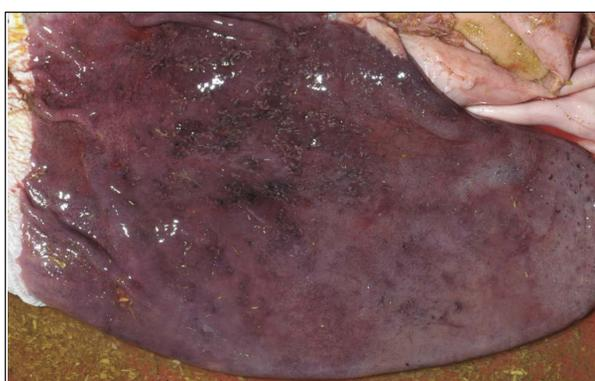

Horse, stomach. Severe congestion and hemorrhages in glandular stomach; margo plicatus on left.



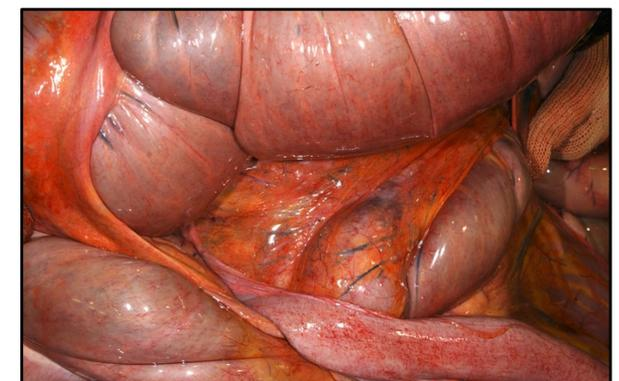

Horse, large colon. Serosal petechiae and congestion.

African Swine Fever



Swine. Huddling due to fever.



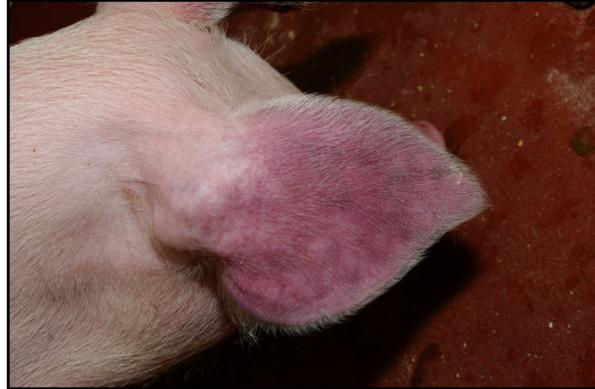

Swine, ear. Petechial hemorrhages, congestion and cyanosis.



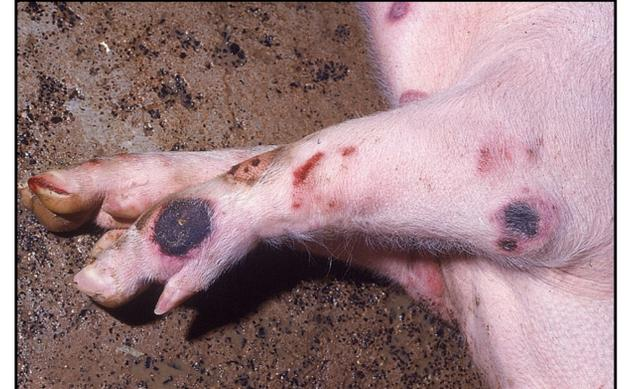

Swine, legs. Multiple areas of necrosis, hemorrhage and ulceration in the skin; these lesions commonly occur over pressure points like the joints in chronic forms of ASF, not commonly seen



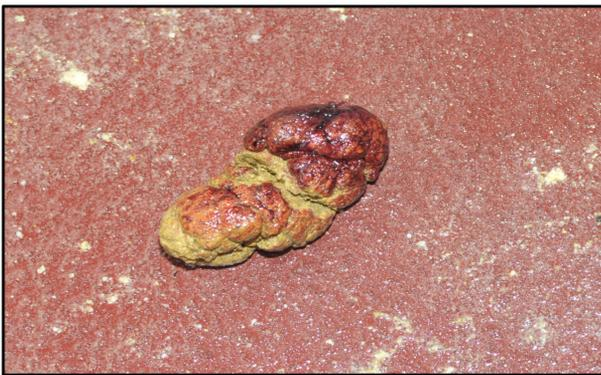

Swine, feces. Soft stool with frank blood



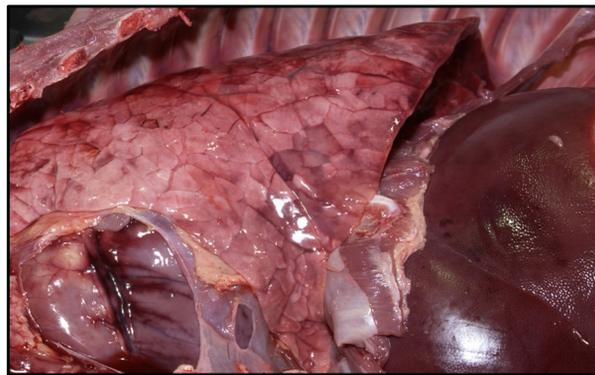

Swine, lung. Severe diffuse interstitial pneumonia and interlobular edema



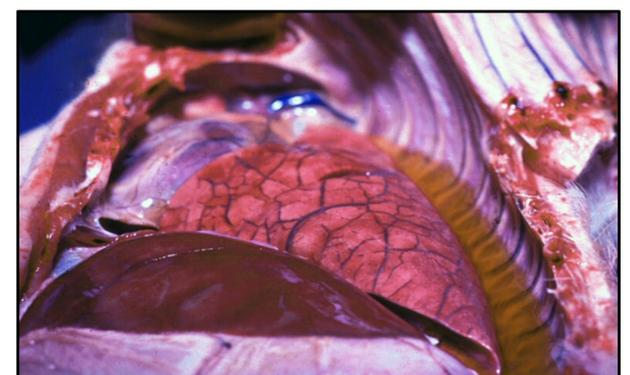

Swine, lung. Marked interlobular edema and hydrothorax.



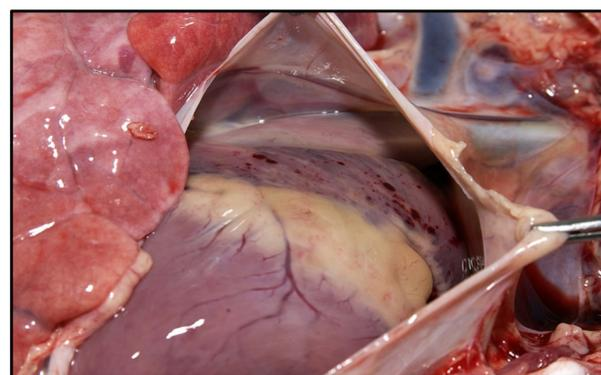

Swine, heart. Moderate multifocal epicardial hemorrhages on atrium



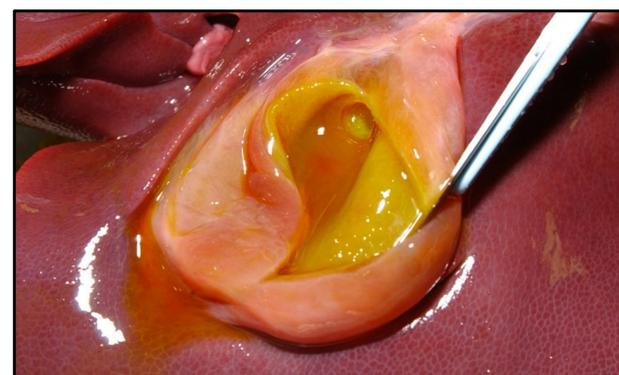

Swine, gall bladder. Gall bladder wall is thickened and edematous



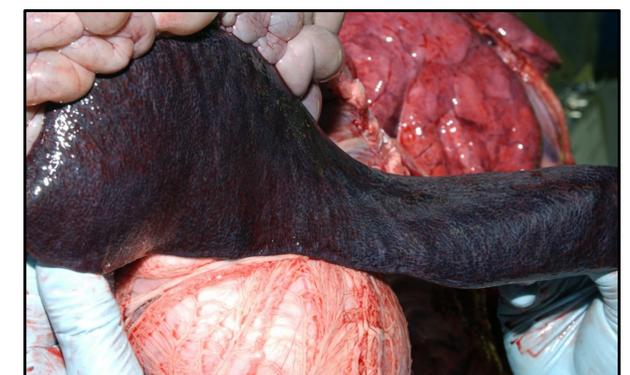

Swine, spleen. Spleen is more than twice normal size and is dark black red



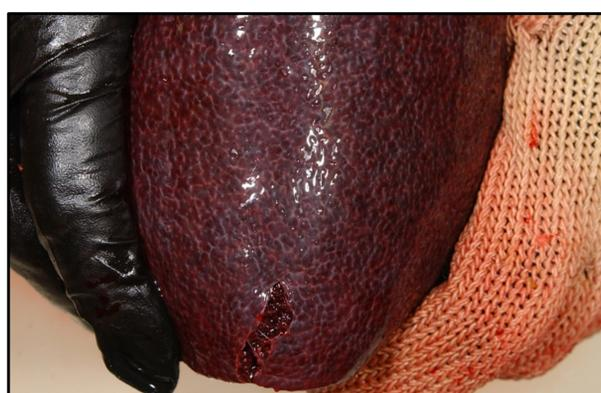

Swine, spleen. Markedly thickened



Swine, spleen. Friable, capsule breaking easily when folded



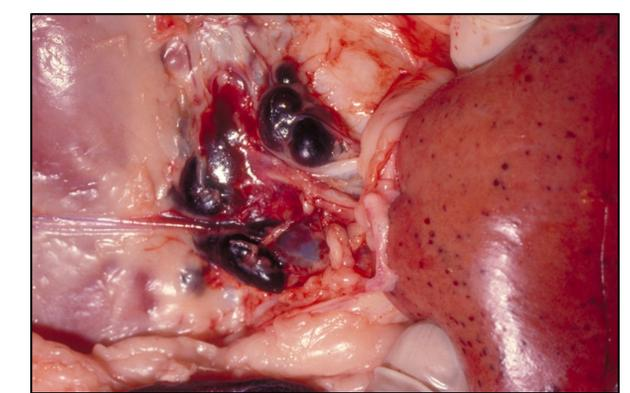

Swine, gastrohepatic lymph node. Marked enlargement and diffuse hemorrhage



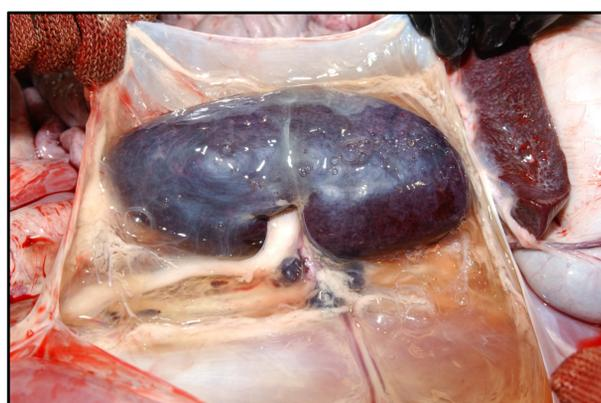

Swine, kidney. Perirenal edema and hemorrhage of perirenal lymph nodes

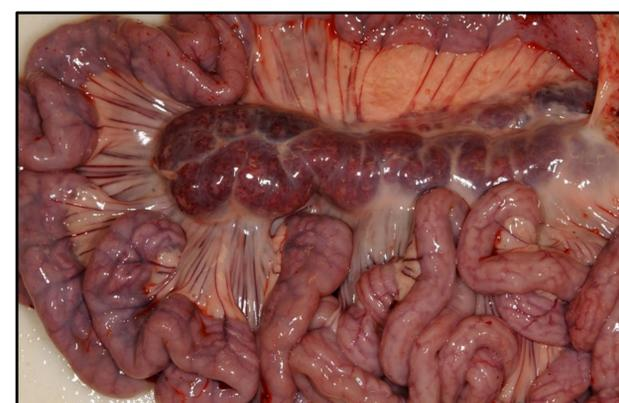

Swine. Mesenteric lymph nodes are enlarged and hemorrhagic



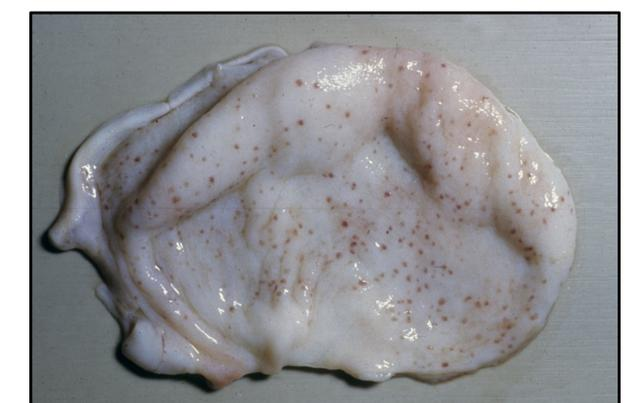

Swine, urinary bladder. Multiple petechial hemorrhages on bladder mucosa.

Classical Swine Fever



Swine. Pigs with high fever huddled together; pig in foreground has cyanotic ears and conjunctivitis.



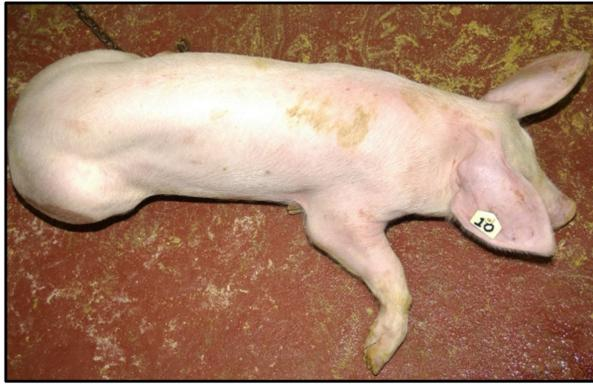

Swine. Ataxia resulting in stumbling and difficulty in standing.



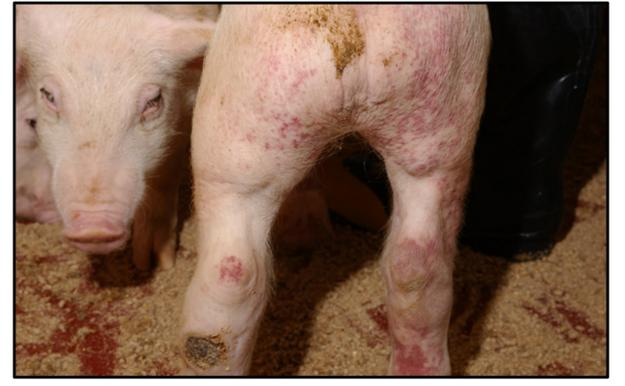

Swine. Numerous petechial hemorrhages along the caudal and lateral sides of the leg.



Swine. Watery feces on the pen floor.



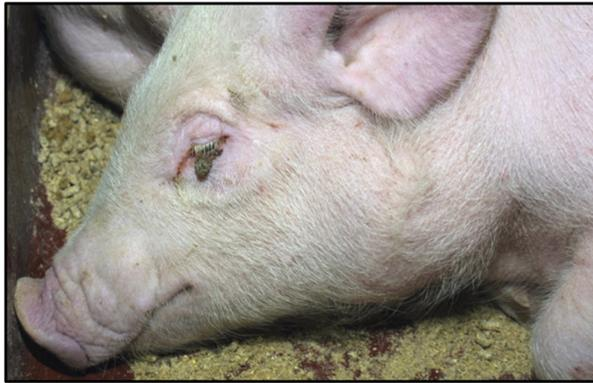

Swine, eye. Crusting of ocular discharge



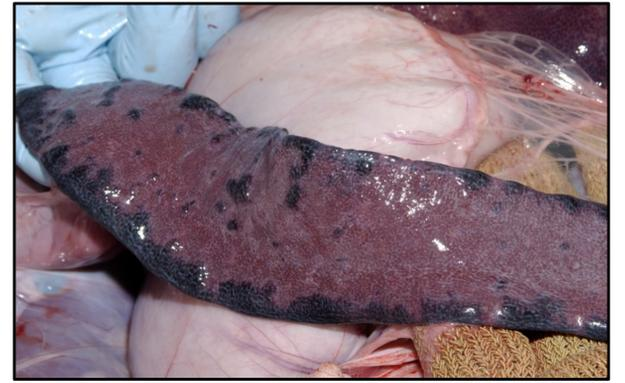

Swine, spleen. Severe multifocal splenic infarcts from a highly virulent strain of CSF.



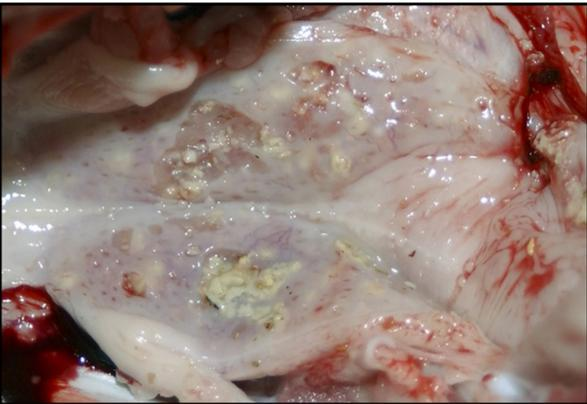

Swine, tonsil. Severe multifocal crypt necrosis



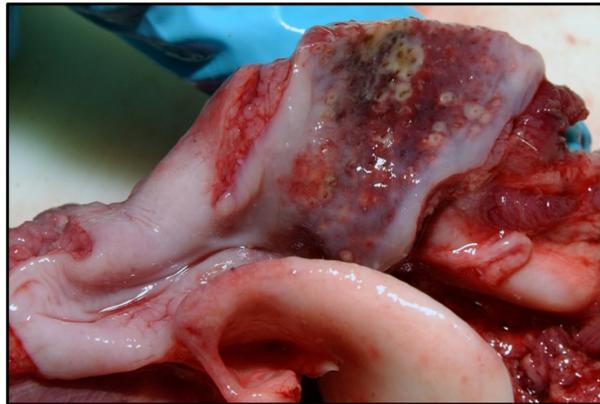

Swine, tonsil. Multifocal crypt necrosis and diffuse congestion



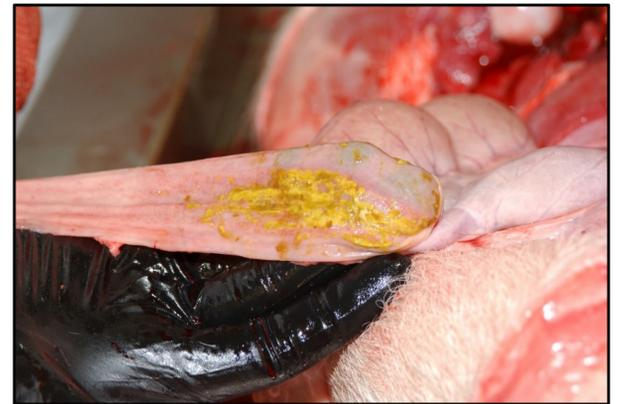

Swine, duodenum. Slight hemorrhage with fibrinous necrotic inflammation of mucosa



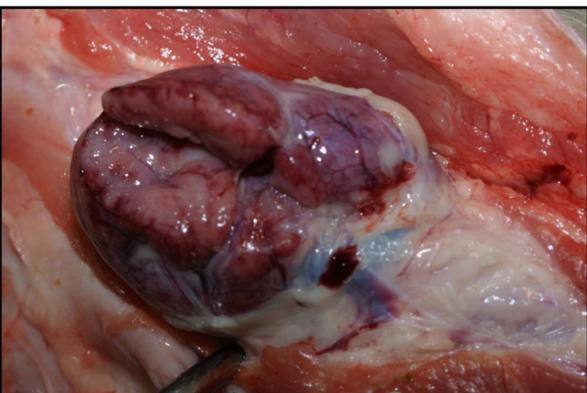

Swine, mandibular lymph node. Slightly enlarged, congested and edematous



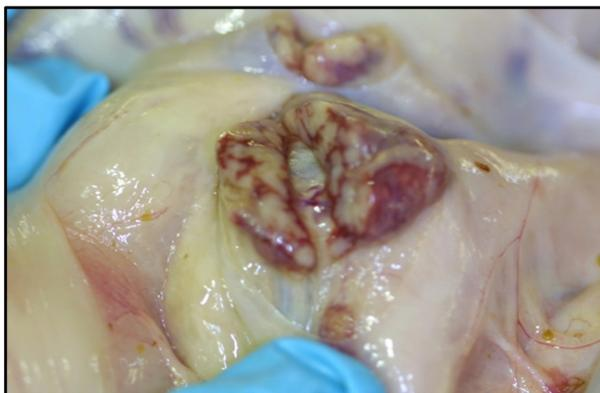

Swine, abdominal lymph node. Enlarged and hemorrhagic



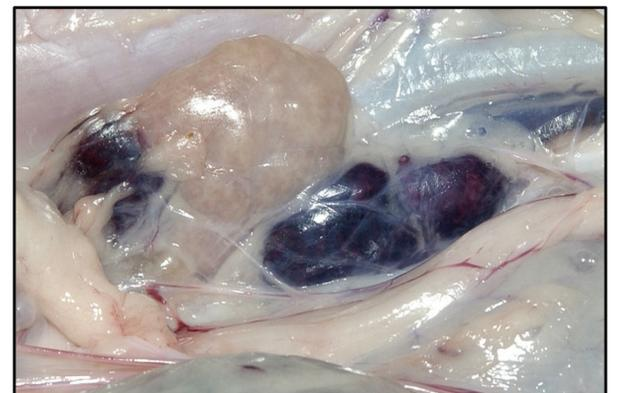

Swine, abdominal lymph node. Enlarged and hemorrhagic



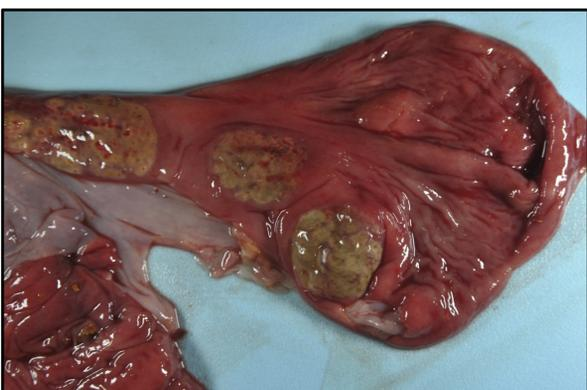

Swine, fibrinous button ulcers of gastrointestinal tract



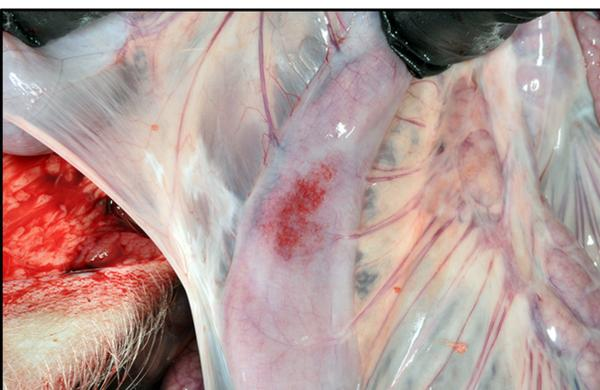

Swine, petechial hemorrhages of serosal surface of gastrointestinal tract



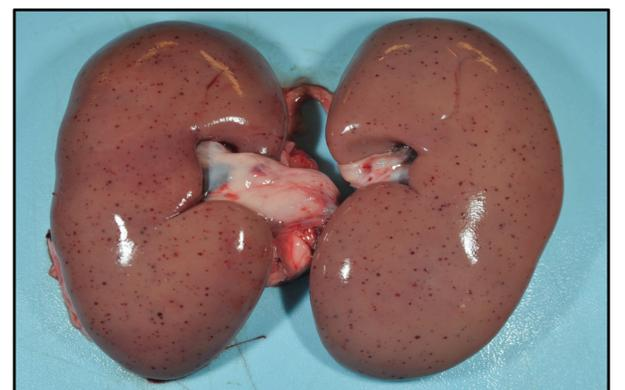

Swine, kidneys. Multifocal cortical petechial hemorrhages sometimes referred to as a "turkey egg kidney"

Contagious Bovine Pleuropneumonia



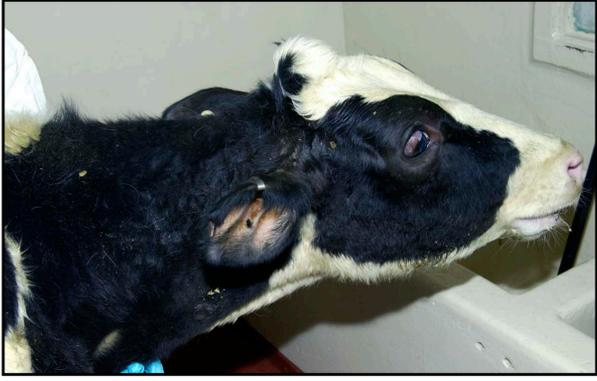

Cow. Dyspnea as demonstrated by open mouth breathing and extension of head and neck



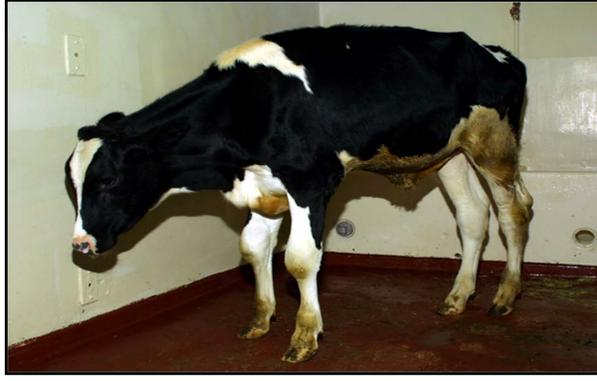

Cow. Swollen carpal and hock joints



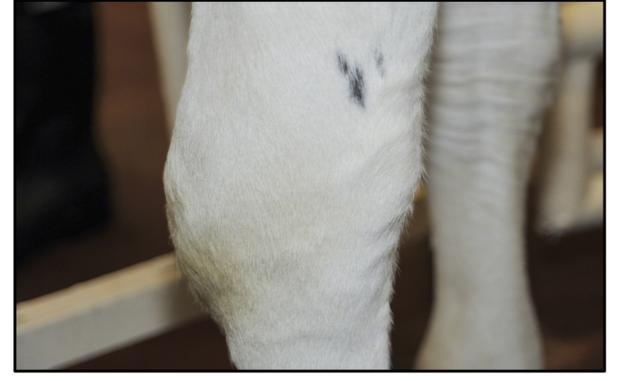

Cow. Swollen carpal and hock joints



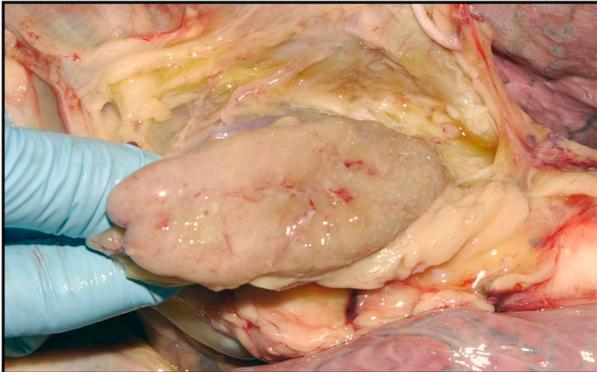

Cow, cut section, mediastinal lymph node. Markedly enlarged mediastinal lymph node and bulging outward on cut section; edema in the lymph node and adjacent connective tissues.



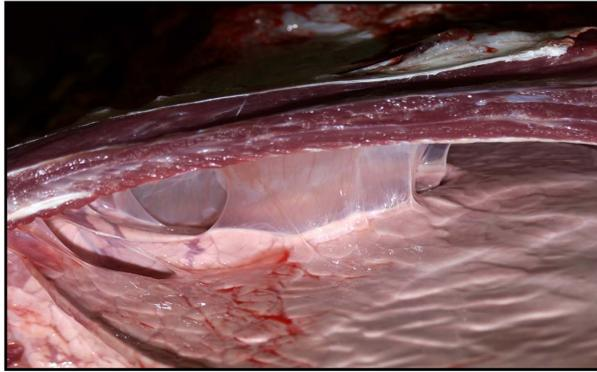

Cow, thoracic cavity. Pleural adhesions between pleura of thoracic wall and lung (adhesions between parietal and visceral pleura)



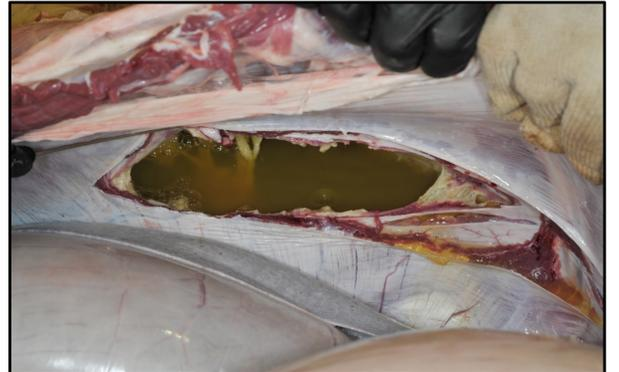

Cow, view from abdominal cavity into thoracic cavity. Incision of diaphragm revealing abundant fluid in thoracic cavity (hydrothorax)



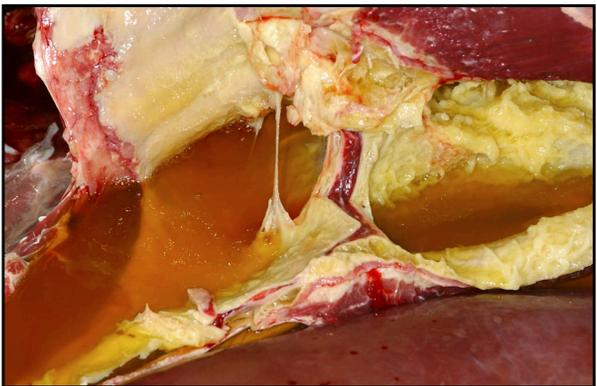

Cow, thoracic cavity. Severe fibrinous and fibrous pleuritis with abundant serous pleural exudate.



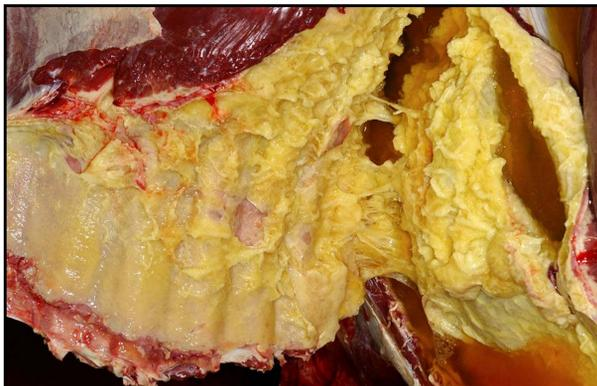

Cow, thoracic cavity. Severe diffuse fibrinous pleuritis of the visceral and parietal pleura with abundant exudate.



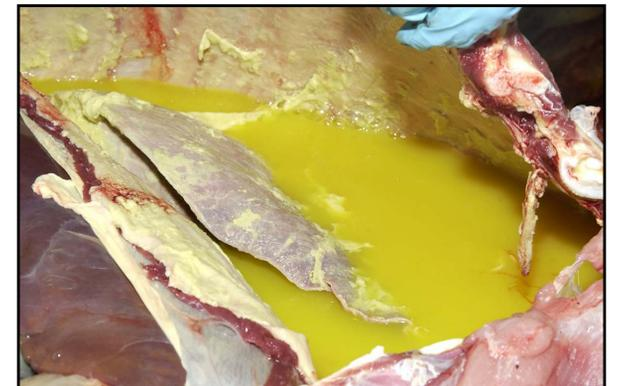

Cow, thoracic cavity. Severe fibrinous pleuropneumonia with pyothorax (suggestive of bacterial secondary infection); thick fibrin on parietal and visceral pleura in a pool of turbid yellow exudate



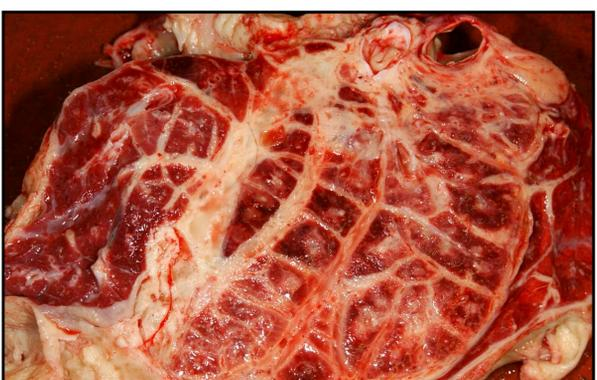

Cow, cut section of lung. Severe chronic necrotizing interstitial pneumonia; tissue shows the classic "marbling" appearance with edema and fibrosis of the interlobular septa.



Cow, lung. Sequestrum composed of pale pink necrotic lung tissue surrounded by a capsule in the center of the cross section.



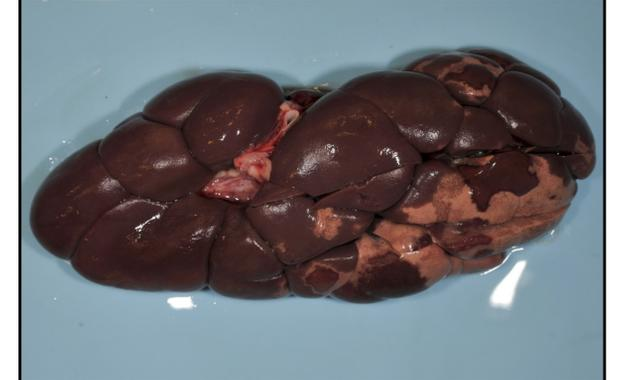

Cow, kidney. Renal infarcts characterized by multifocal to coalescing light areas with moderate fibrosis



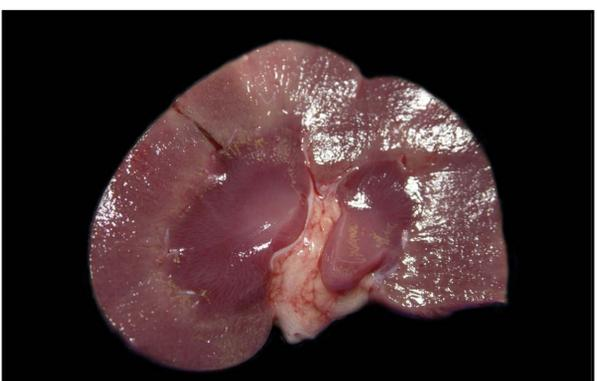

Cow, cut section of kidney. Note the pale, triangular, renal cortical infarct.

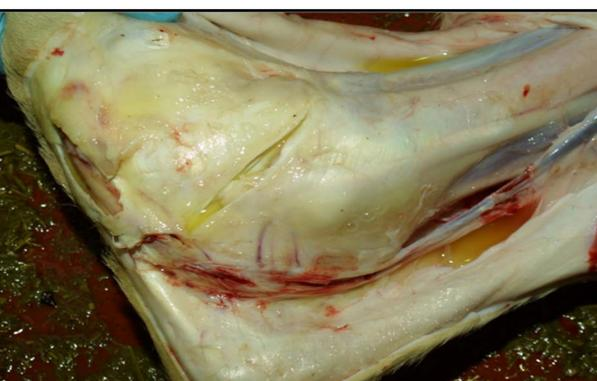

Cow, tibiotarsal joint. Thickened joint capsule, periarticular edema and increased synovial fluid



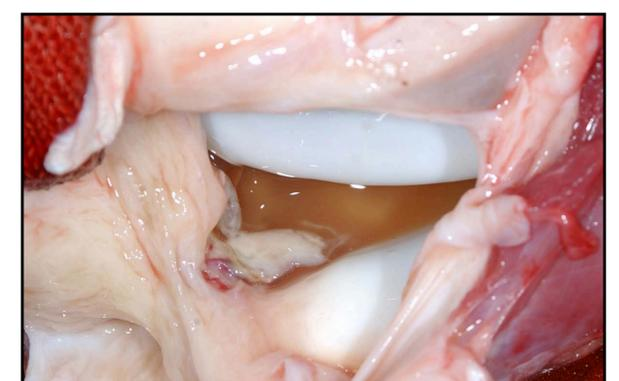

Cow, joint. Marked fibrinous synovitis; excessive joint fluid and white strands of fibrin are floating within the joint fluid.

Rift Valley Fever



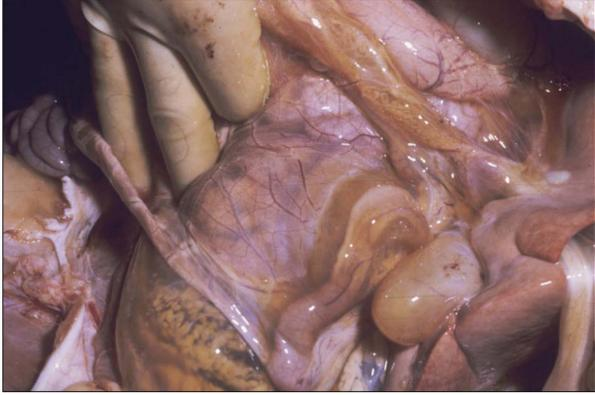

Bovine, fetus, intestine. Marked mesenteric and serosal edema



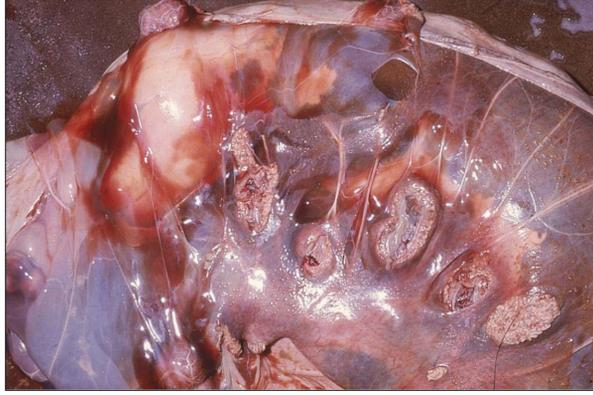

Bovine, aborted fetus and placenta. Edema, excessive amniotic fluid (hydramnion) and hemorrhage; thickened and edematous cotyledons and inter-cotyledon area



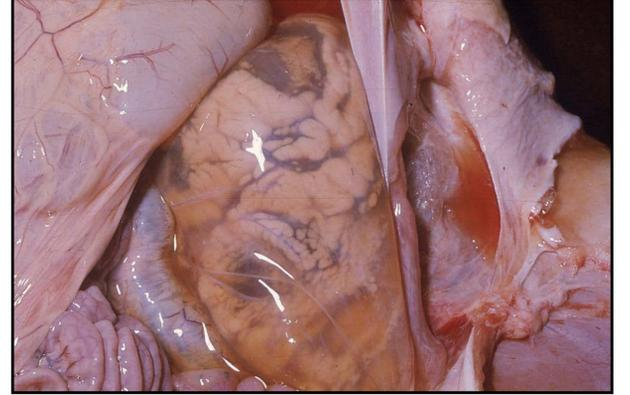

Sheep, fetus, kidney. Marked perirenal edema.



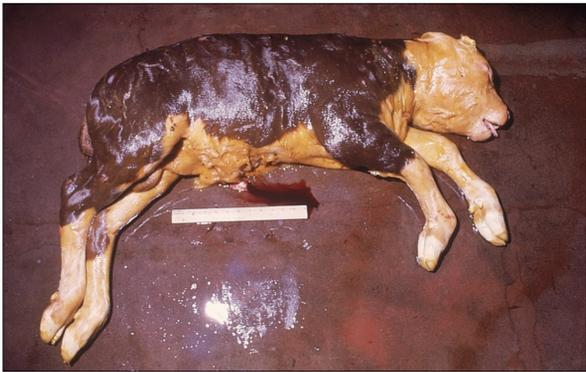

Bovine fetus. Skin of this emphysematous fetus is stained with meconium.



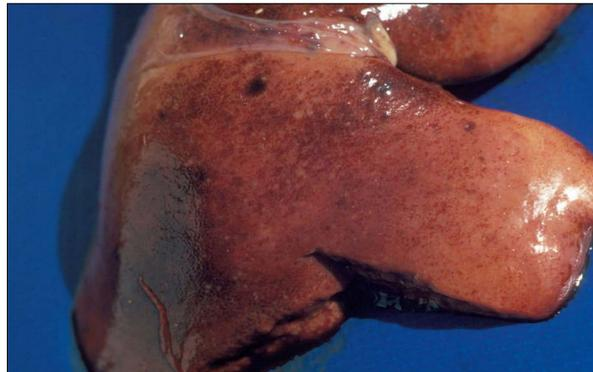

Newborn lamb, liver. Diffuse pale necrosis with locally extensive hemorrhage



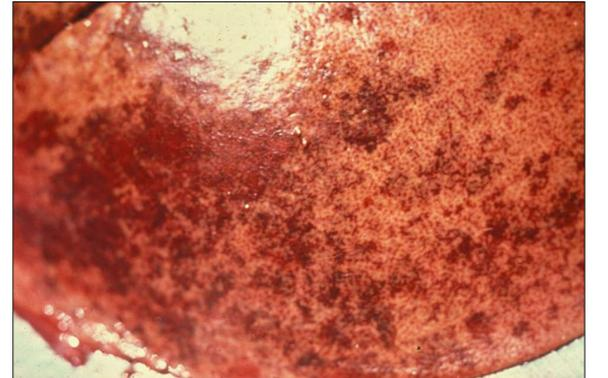

Newborn lamb, liver. Multifocal to submassive hepatic necrosis with multifocal hemorrhages.



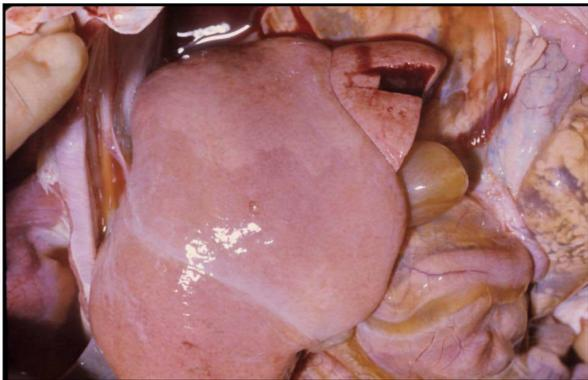

Cow, liver. Parenchyma is diffusely pale due to massive necrosis; note the severe edema in the adjacent mesentery



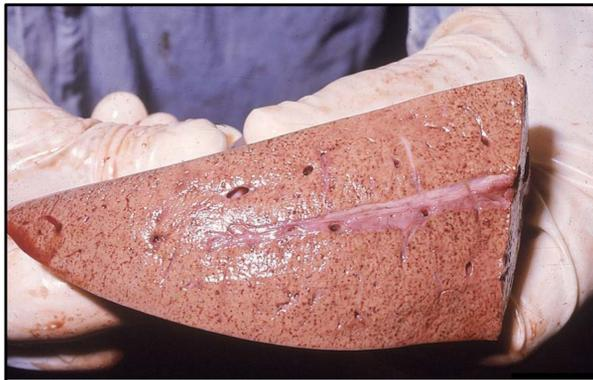

Cow, liver. Cut surface of swollen liver, pale with petechial hemorrhages in parenchyma



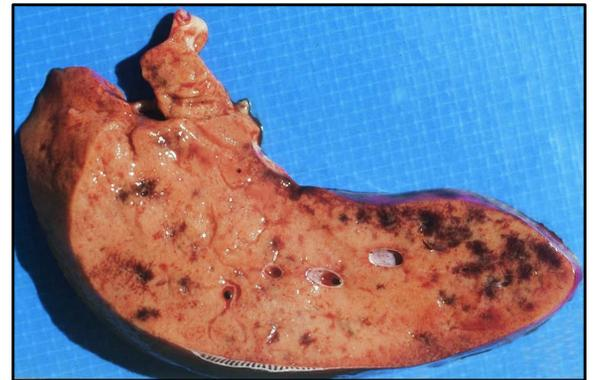

Sheep, liver. Cut surface of liver is pale, swollen and contains multiple foci of hemorrhage



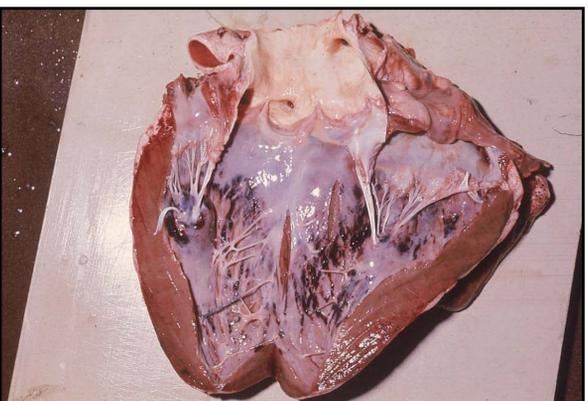

Sheep, heart. The ventricular endocardium contains many hemorrhages



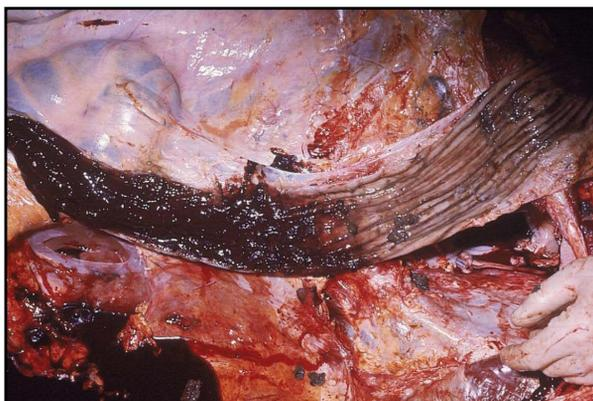

Sheep, colon. Severe hemorrhagic colitis



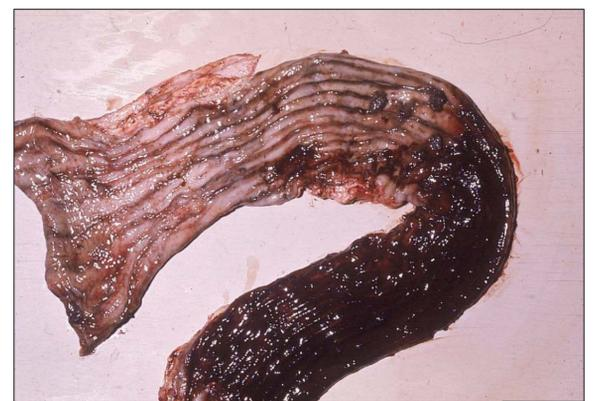

Sheep, colon. Severe, locally extensive mucosal hemorrhage



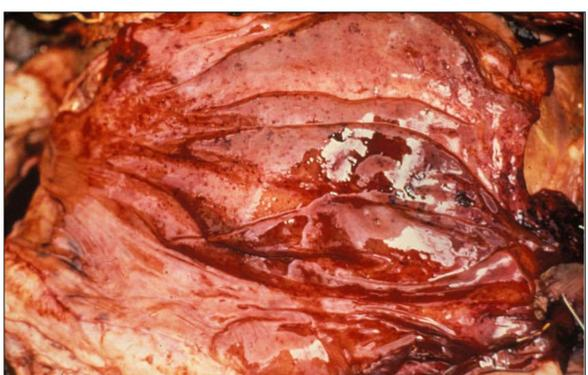

Sheep, abomasum. Multifocal hemorrhage and diffuse mucosal edema.



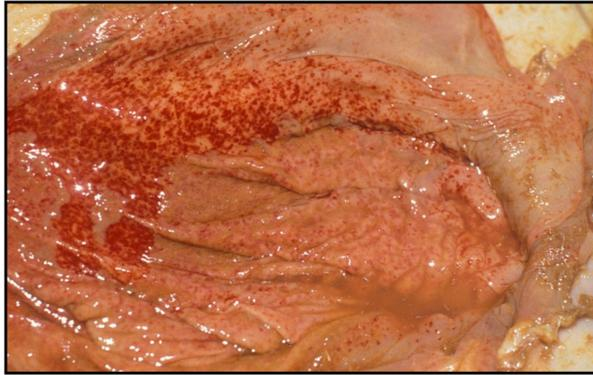

Sheep, abomasum. Locally extensive petechial hemorrhages and diffuse edema with multifocal pale necrotic foci in the mucosa



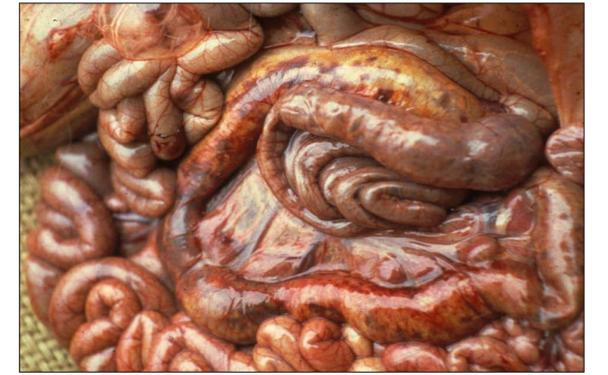

Sheep, fetus, kidney. There is severe perirenal edema

Avian Influenza



Chicken. Severe depression with congestion of the wattles and combs



Chicken. Cyanotic comb and wattles



Chicken. Open mouth breathing with moderate edema of the comb and wattles



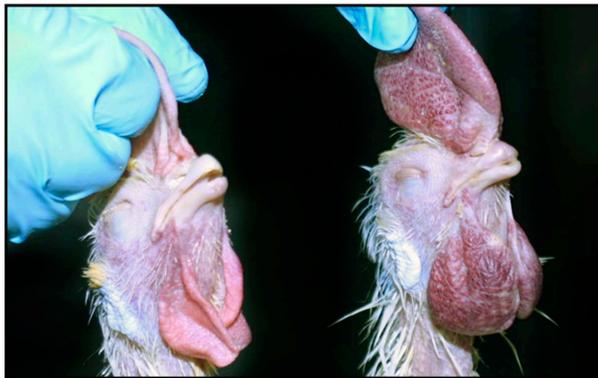

Chicken. Comparison of severe edema in the wattle and comb in bird on right versus normal comb and wattle in the bird on the left



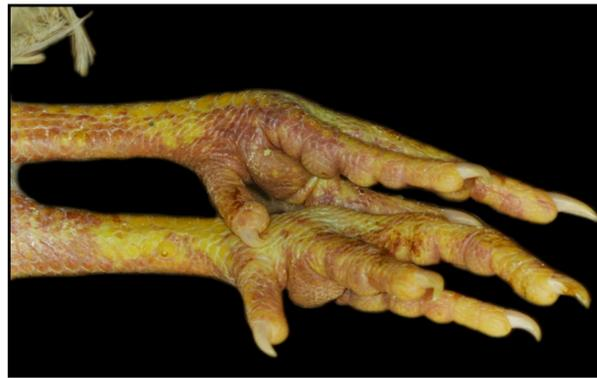

Chicken, Tarsal joints and shanks. Marked ecchymotic hemorrhages and edema



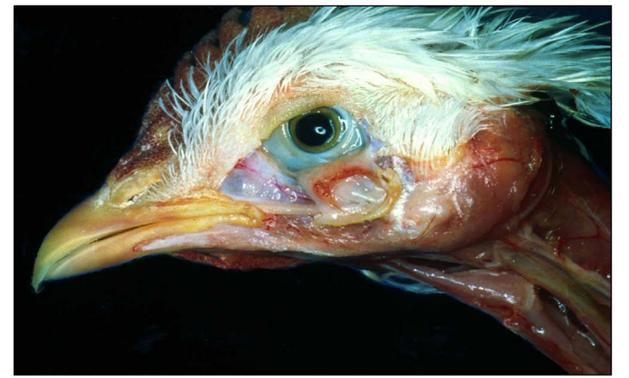

Chicken, head. Mild periorbital and facial edema



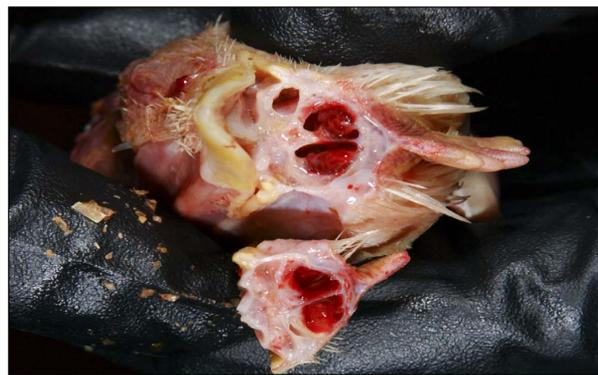

Chicken, cross section of sinuses. Inflammation and hemorrhaging of sinuses



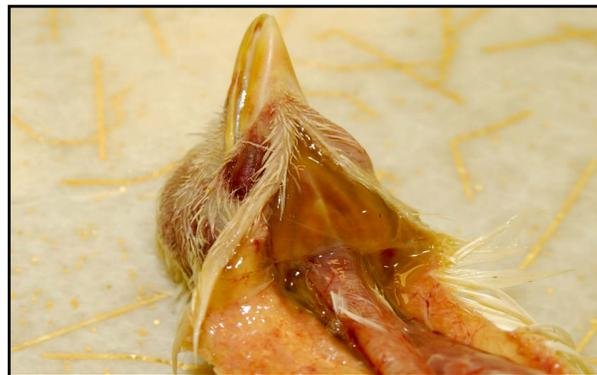

Chicken, head. Submandibular edema



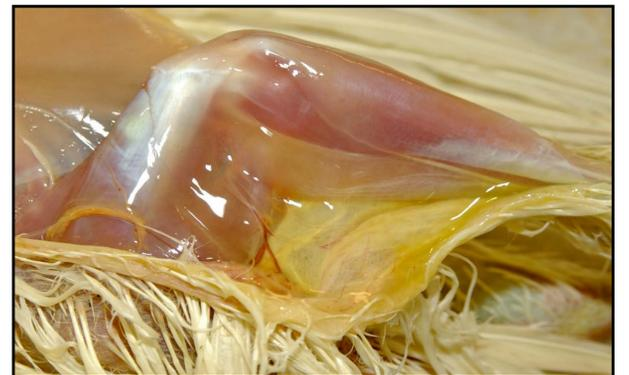

Chicken. Leg edema



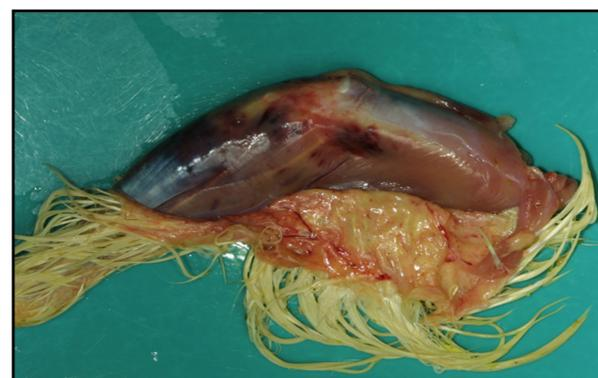

Chicken. Multifocal intramuscular hemorrhages of leg



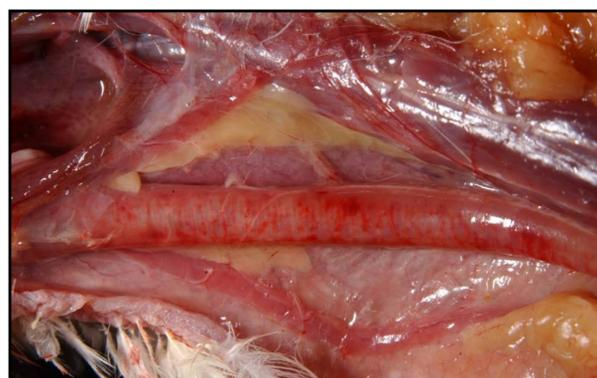

Chicken, trachea. Multifocal petechial hemorrhages



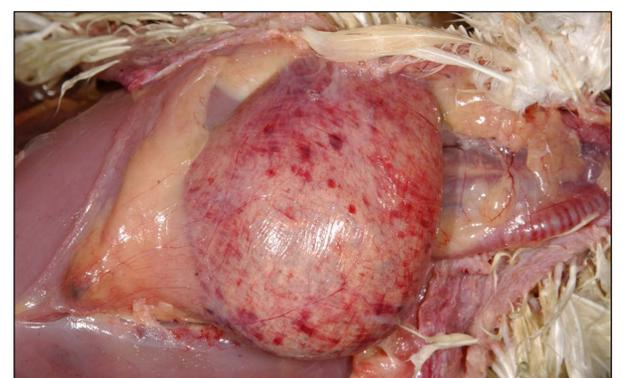

Chicken, crop. Multifocal petechial hemorrhages on serosa.



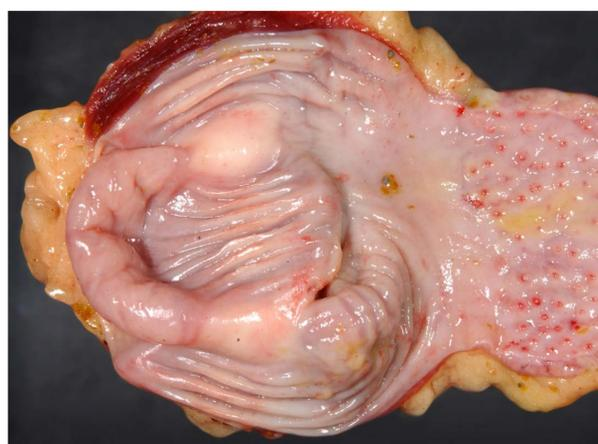

Chicken, proventriculus. Hemorrhage of glandular crypts; ventriculus; rare mucosal petechial hemorrhages.



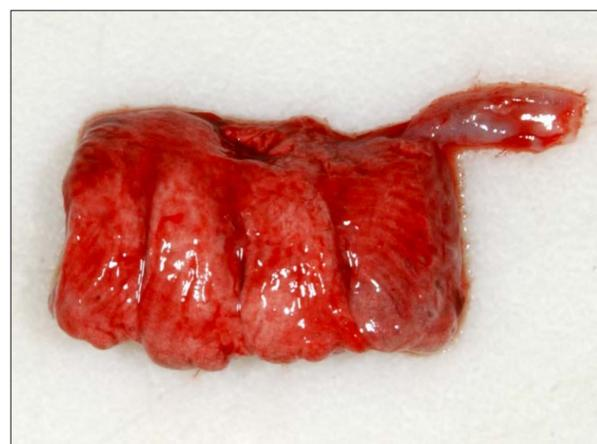

Chicken, lung. Pulmonary hemorrhage and edema



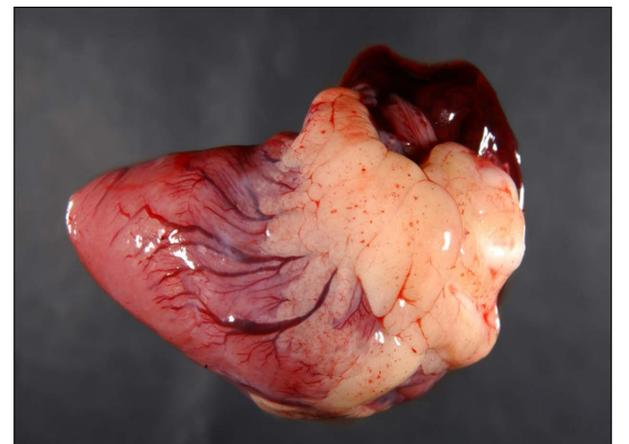

Chicken, heart. Multifocal petechial hemorrhages in the epicardium and epicardial adipose

Newcastle Disease



Chicken. Unilateral wing paralysis and leg paresis; ataxia



Chicken. Down bird that is unable to stand



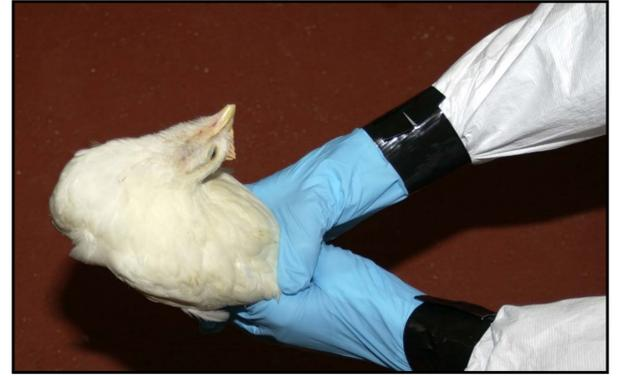

Chicken. Torticollis



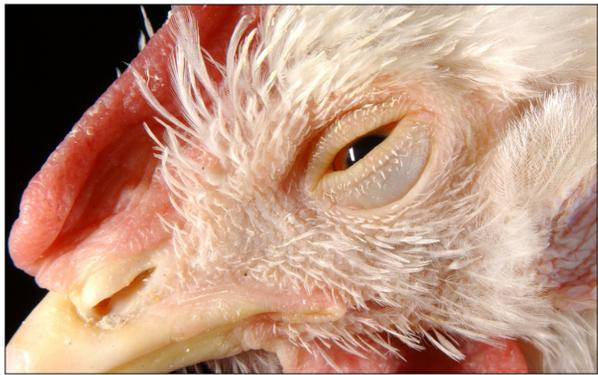

Chicken. Peri-orbital edema and ruffled feathers



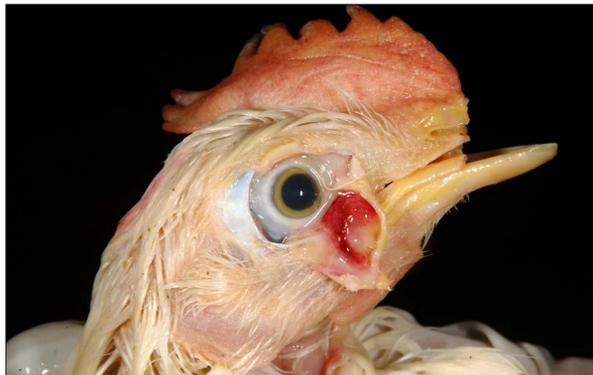

Chicken. Lower eyelid with hemorrhage and edema



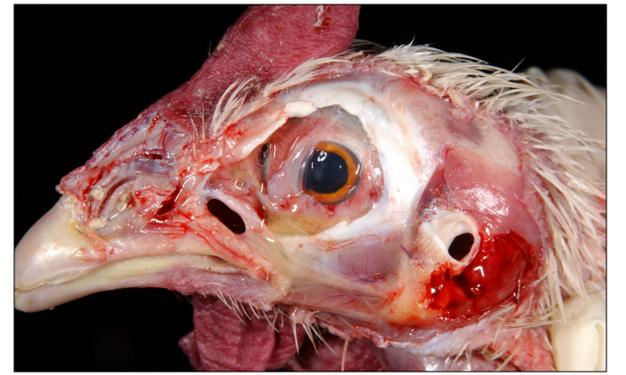

Chicken. Facial and peri-orbital edema



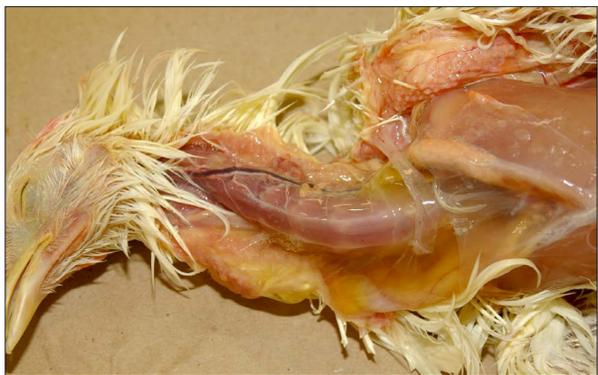

Chicken, trachea. Subcutaneous cervical edema



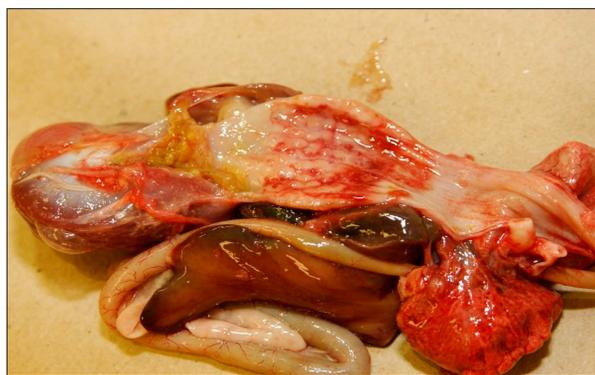

Chicken, intestine. Proventricular hemorrhages



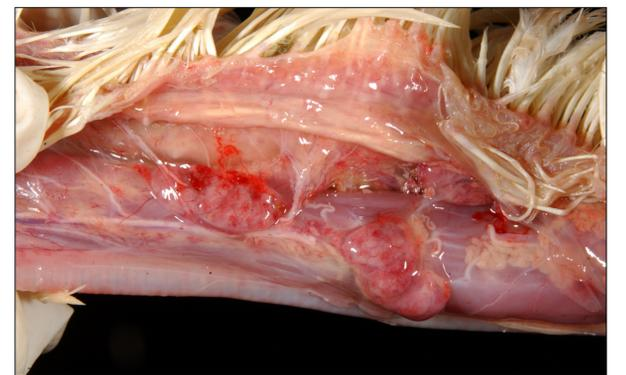

Chicken, trachea. Marked subcutaneous and thymic hemorrhages



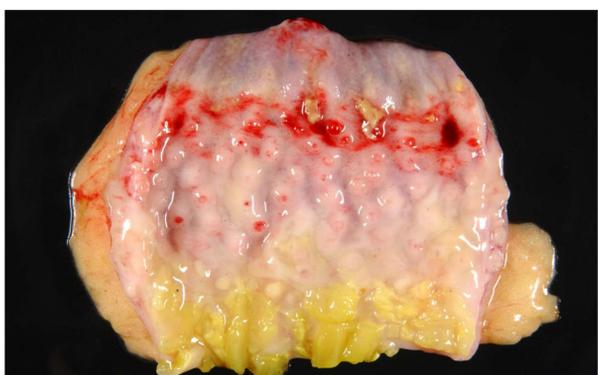

Chicken. Proventriculus. Linear hemorrhage and necrosis at the junction of the proventriculus and esophagus. Multifocal hemorrhages on the proventricular papillae



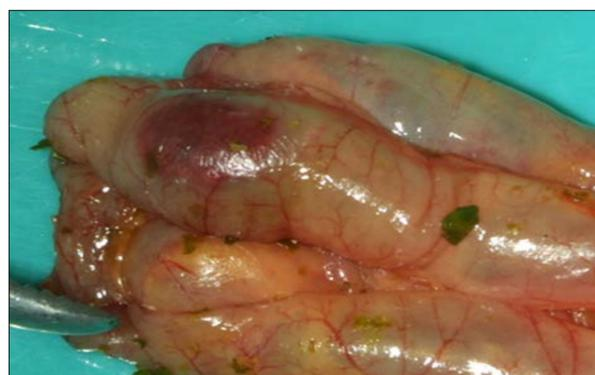

Chicken, intestine. Focal intestinal hemorrhage GALT



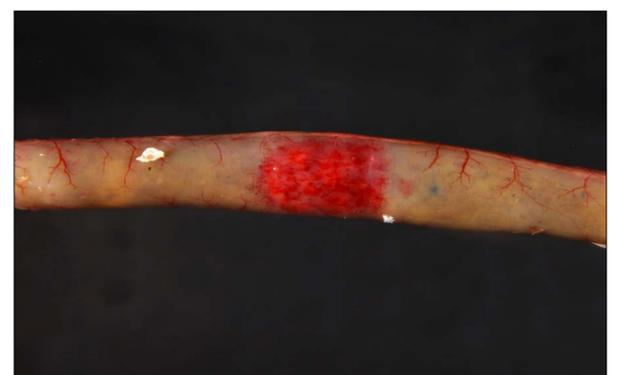

Chicken, intestine. Focal hemorrhage in the intestine.



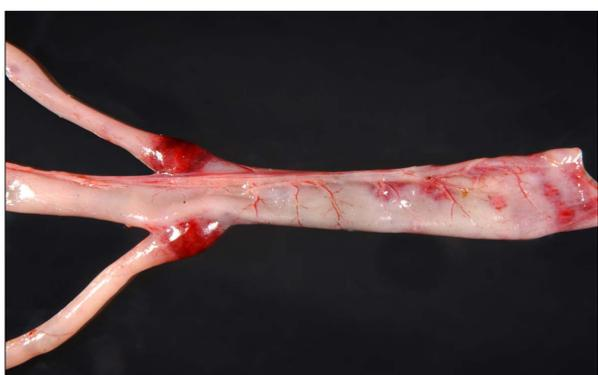

Chicken. Hemorrhage of the cecal tonsils visible through the serosa



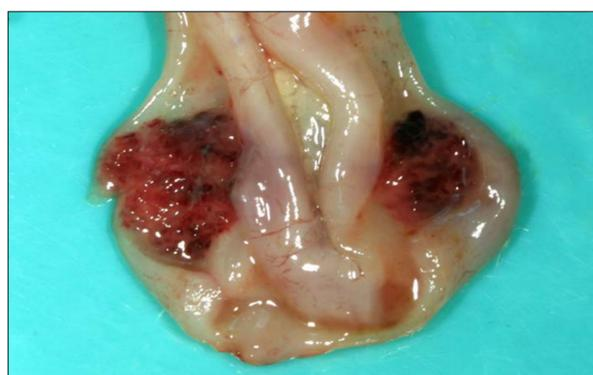

Chicken, cecum. Cecal tonsil hemorrhages



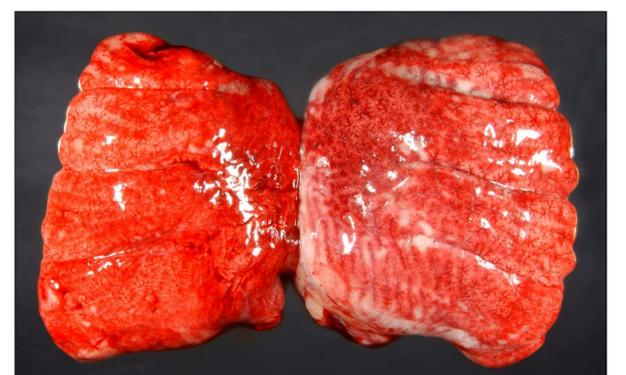

Chicken, lungs. Marked pulmonary congestion and edema.

Sheep pox



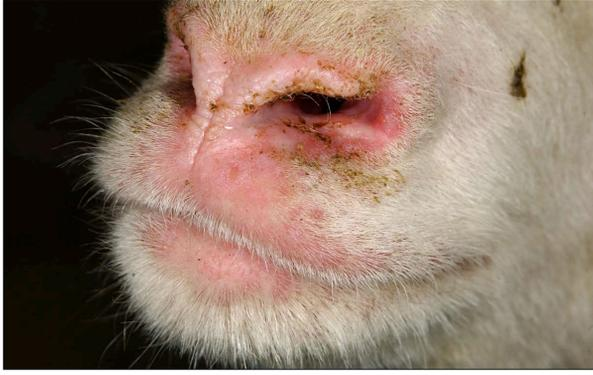

Sheep, muzzle. Generalized hyperemia of the nares and lips with multiple small macules



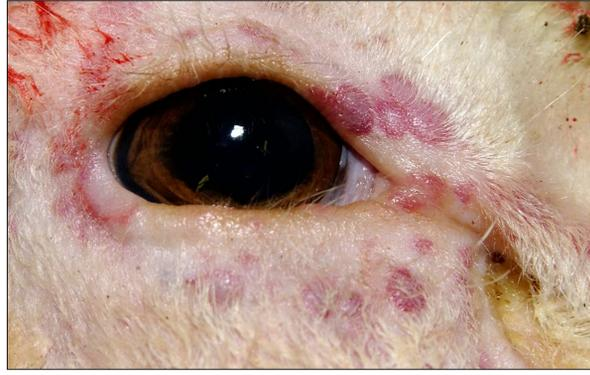

Sheep, periorbital region. Macules, papules and pustules



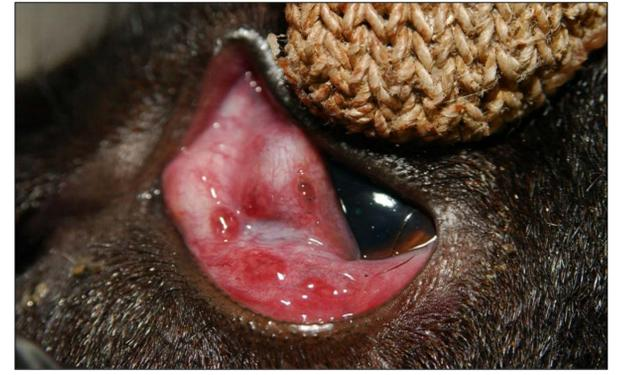

Sheep. Small hemorrhagic, pox lesions on conjunctiva and nictitating membrane



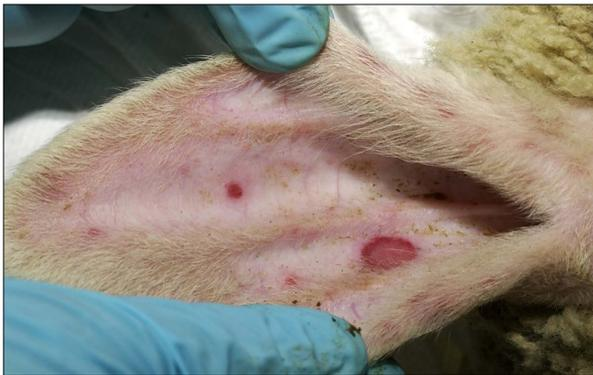

Sheep, ear. Macules and papules



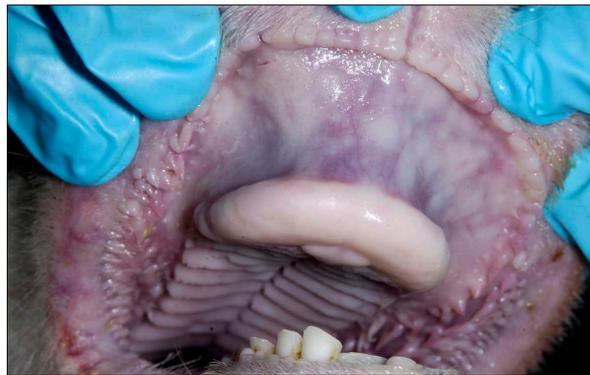

Sheep, upper lip. Multiple coalescing, pale pox lesions in the upper lip



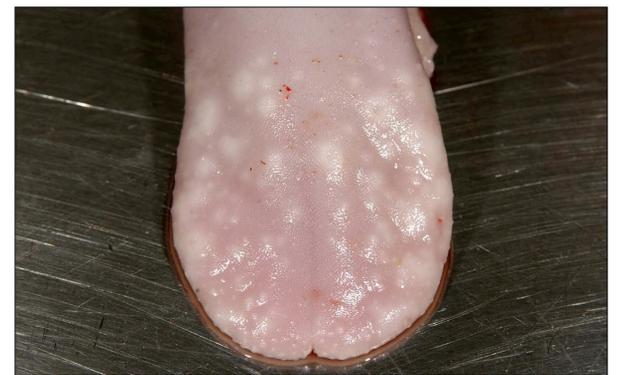

Sheep, dorsal tongue. Multifocal papular glossitis



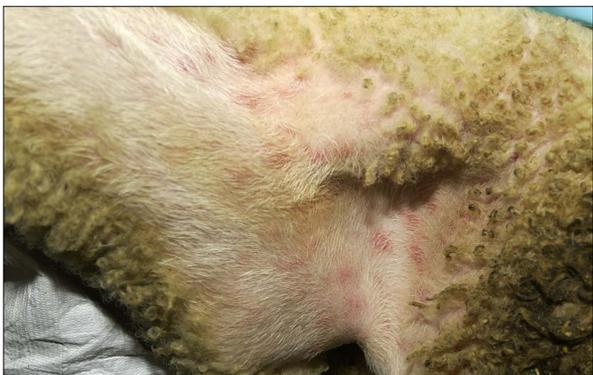

Sheep, axilla. Multiple discrete papules



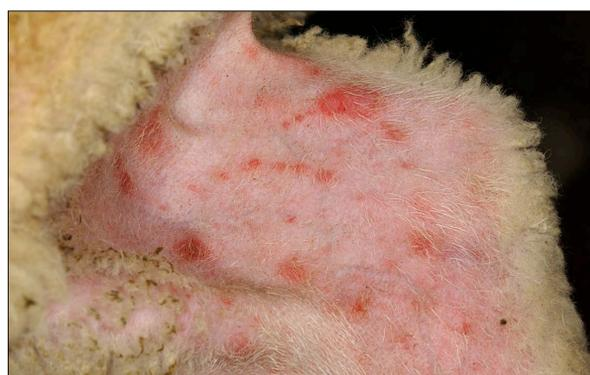

Sheep, axillary skin. Early skin lesion composed of multiple small red foci



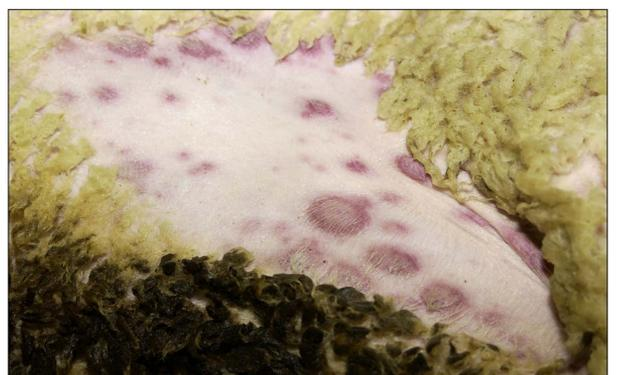

Sheep, inguinal skin. Multifocal discrete pox papules with central areas of necrosis



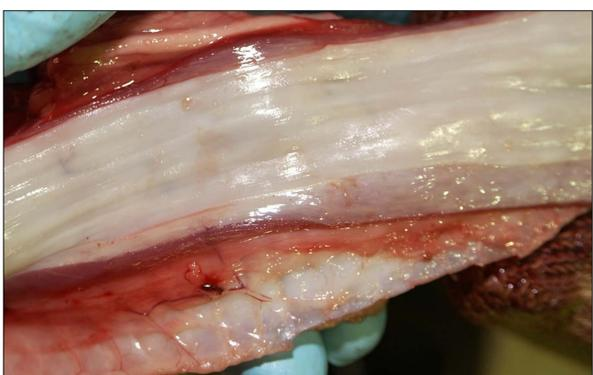

Sheep, esophagus. Small circumscribed raised white pox nodules in the mucosal lining of the esophagus



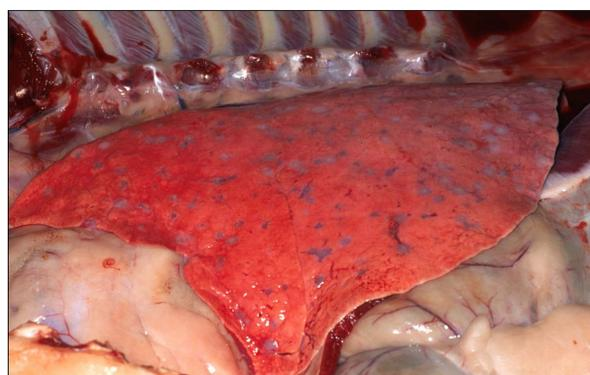

Sheep, lung. Multifocal, mottled purple-white pox lesions distributed throughout parenchyma of the lung



Sheep, lung. Numerous firm, dark red pox nodules distributed throughout all the lung lobes



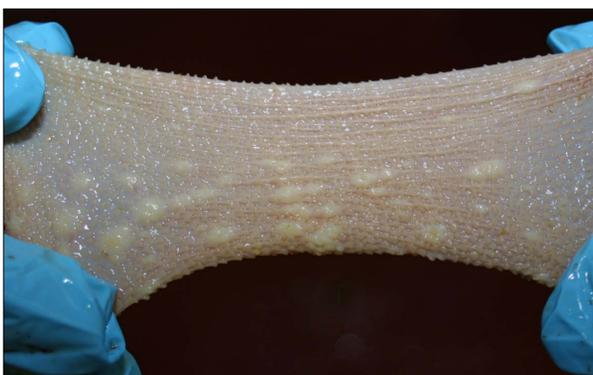

Sheep, rumen. Multifocal papular rumenitis



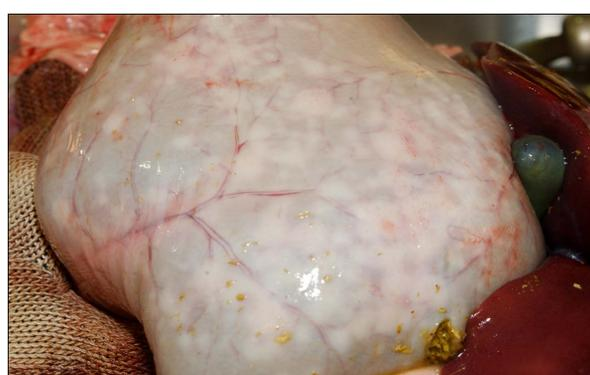

Sheep, rumen. Diffuse blanched areas seen through rumen wall

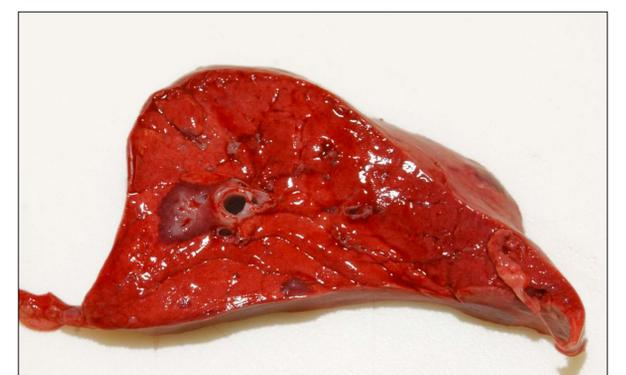

Sheep, lung. Cross-section of lung with internal pox nodule peripheral to bronchiole

Heartwater



Sheep, head. Foam extruding from nares of sheep



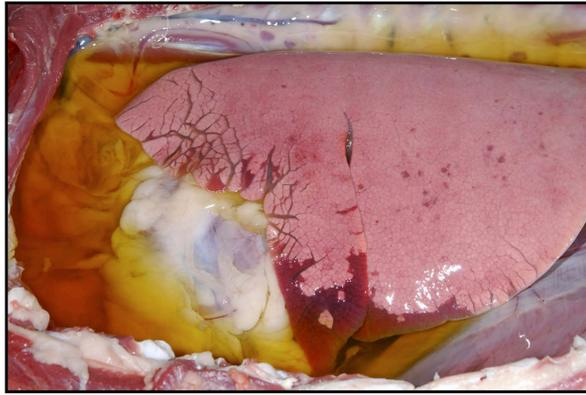

Sheep, lung. Severe hydrothorax, pulmonary edema as shown by the widened interlobular septa and failure of the lung to collapse; atelectasis in dark purple ventral portion of the lung



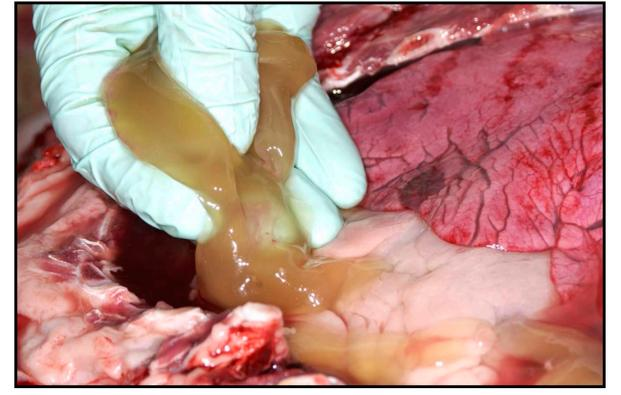

Sheep, thoracic cavity. Fibrin clots in the thoracic fluid demonstrate the protein-rich nature of the effusion; marked interlobular edema in the lung



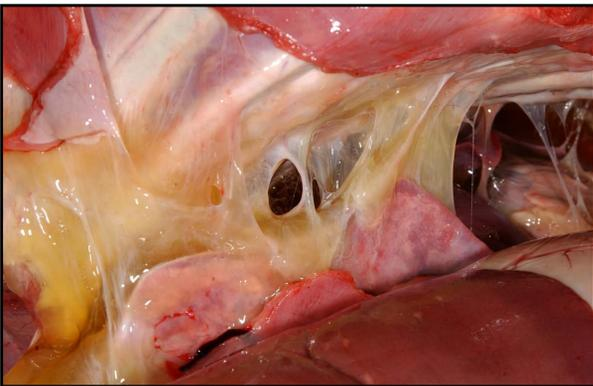

Sheep, thoracic cavity. Fibrinous hydrothorax with fibrin adhering the lung to the thoracic wall (adhesions between parietal and visceral pleurae)



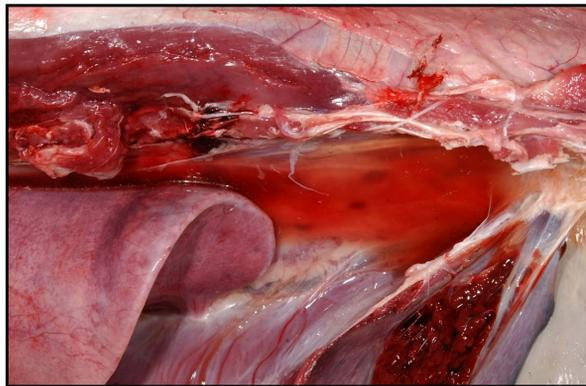

Sheep, thoracic cavity. Serosanguineous thoracic fluid and severe pulmonary edema



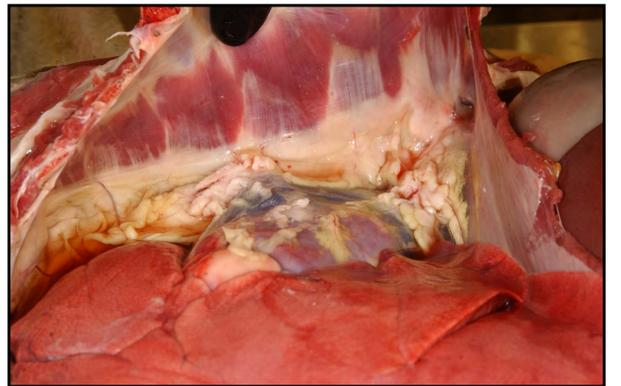

Sheep. Step by step extraction of pericardial fluid: open thoracic cavity to expose cardiac area



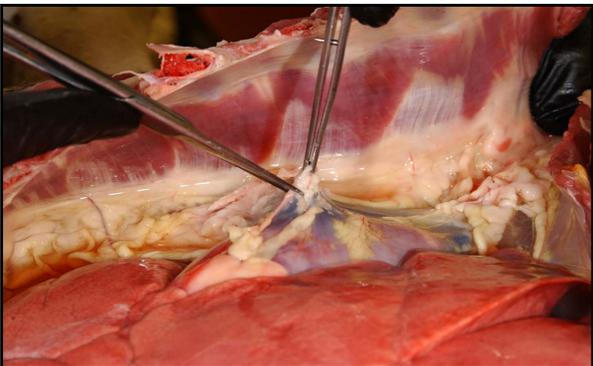

Sheep. Step by step extraction of pericardial fluid: with forceps, grasp and tent pericardium



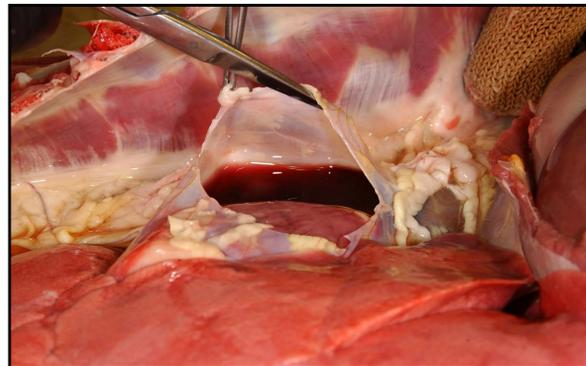

Sheep. Step by step extraction of pericardial fluid: with straight, blunt scissors, make small incision of tented pericardium



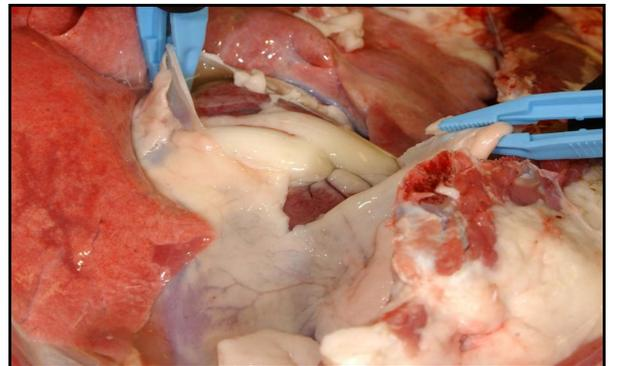

Sheep. Step by step extraction of pericardial fluid: observe fluid, color, quantity, opacity



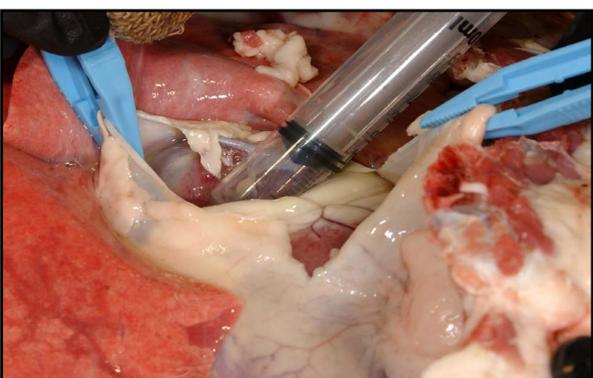

Step by step extraction of pericardial fluid: collect fluid with syringe (no needle)



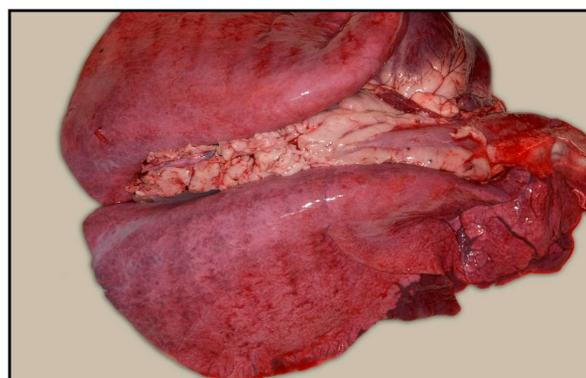

Sheep, lungs. Severe pulmonary edema. Lungs fail to collapse, are reddened, and have multiple rib impressions



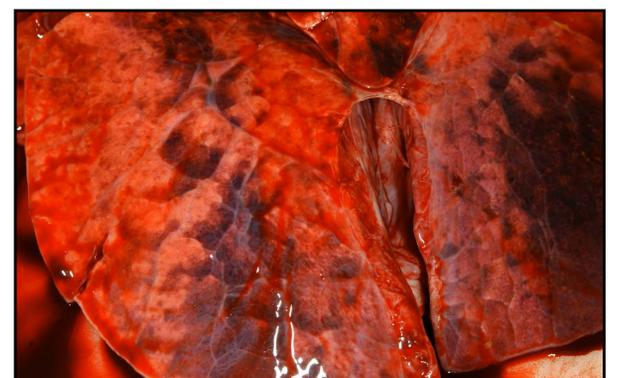

Sheep, lungs. Multifocal congestion and edema



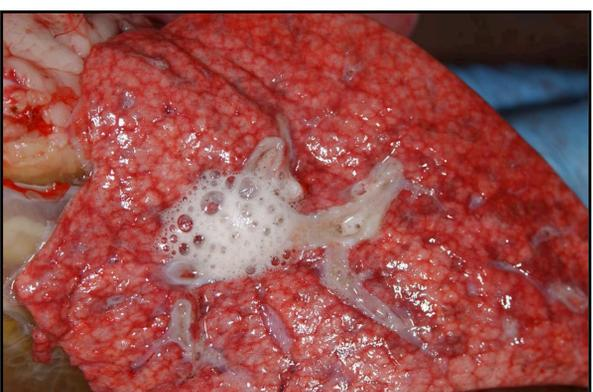

Sheep, cut section of lung. White foam fills the bronchi and other airways indicating pulmonary edema



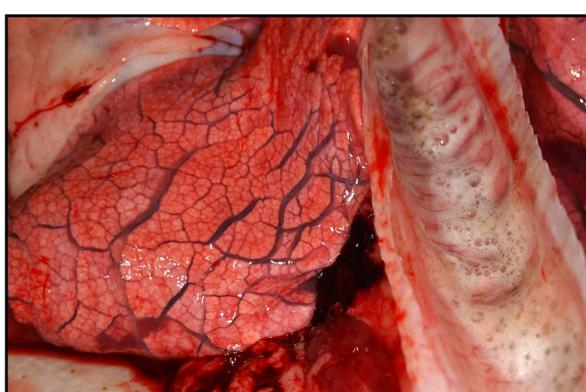

Sheep, lung and trachea. Severe interlobular pulmonary edema and froth in trachea



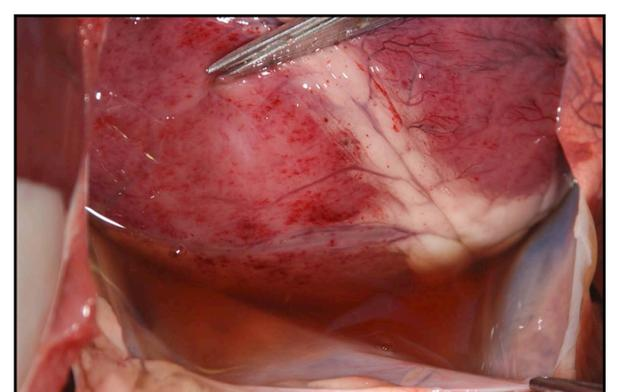

Sheep, heart. Marked hydropericardium ("heartwater") and numerous epicardial petechial hemorrhages

Foot and Mouth Disease



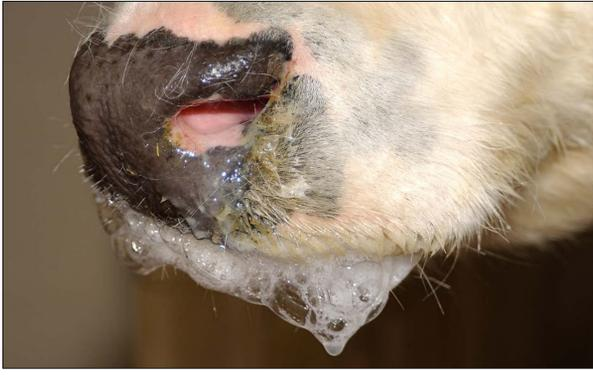

Cow. Ptyalism and nasal discharge



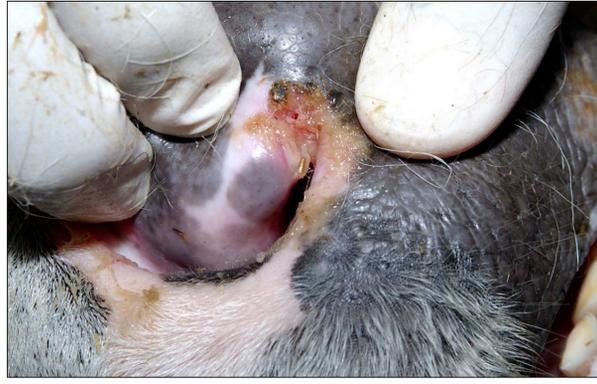

Cow, alar fold. Erosion and exudate



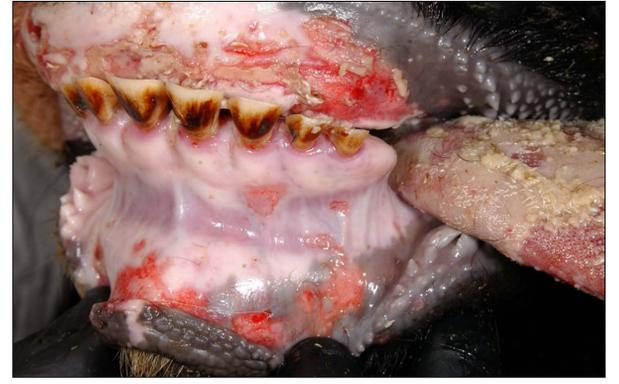

Cow, lower labial vestibule: multiple coalescing erosions; Dental pad: more advanced erosions with sloughing of mucosal tissue



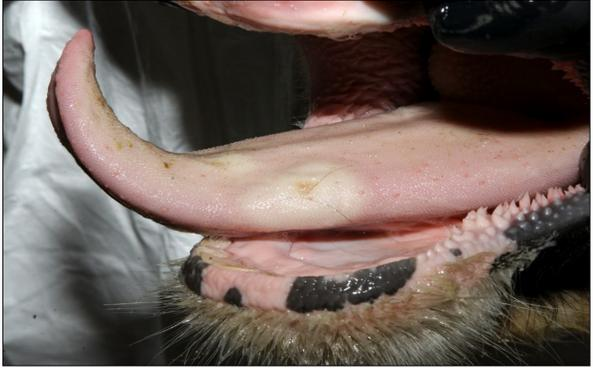

Cow, tongue. blanching area of border of tongue with early vesicle formation



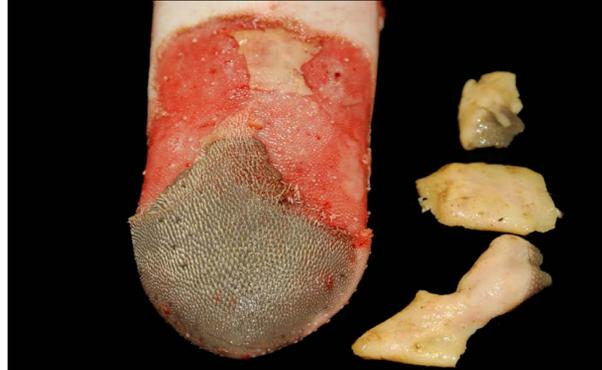

Cow, tongue. Glossitis associated with recently detached portions of lingual epithelium



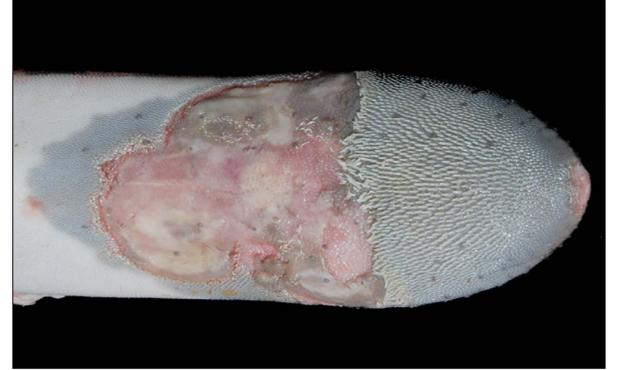

Cow, tongue. Area of detached epithelium probably resulting from coalescence of several smaller vesicular lesions; early re-epithelialization (healing)



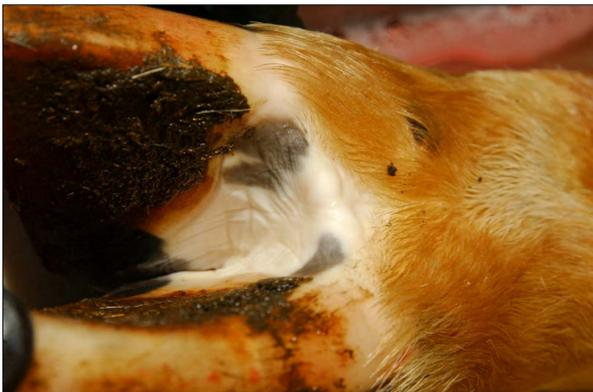

Cow, dorsal aspect of interdigital space. Blanching epithelium of interdigital space and coronary band. Very early infection.



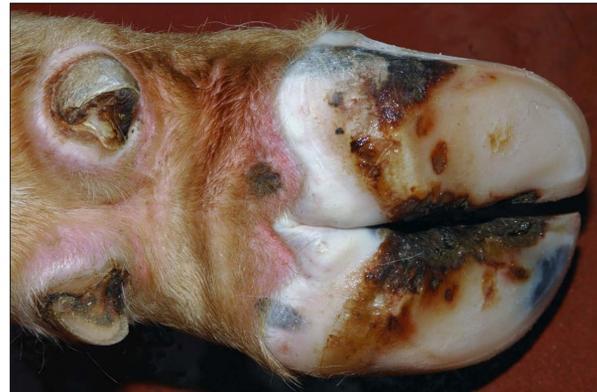

Cow, plantar coronary bands of hoof and dewclaws. Skin adjacent to the coronary bands of hoof and dew claws is hyperemic; epithelium of coronary bands and interdigital is blanching



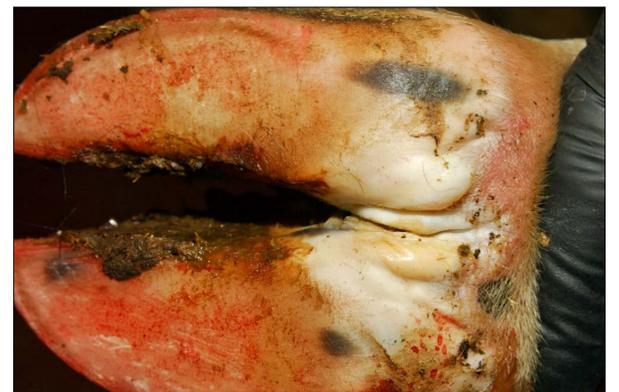

Cow, plantar aspect of foot. Hyperemia of coronary bands with initiation of large vesicle or bullae on bulbs of feet and interdigital space



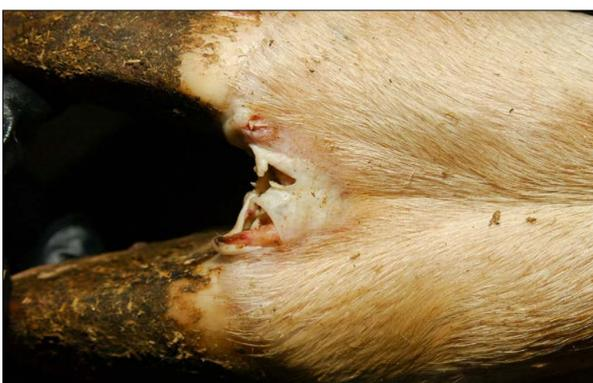

Cow, dorsal coronary band. Recently ruptured vesicles along the coronary band epithelium



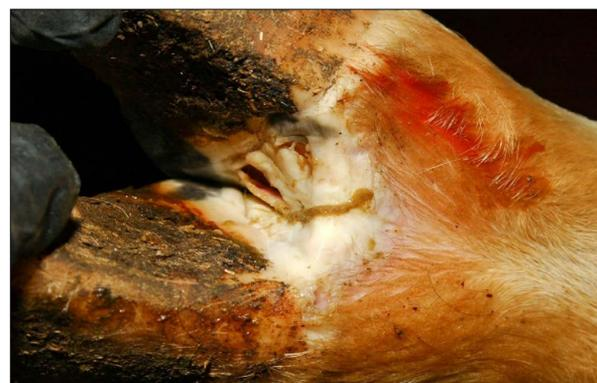

Cow, interdigital space. Ruptured vesicle in the interdigital space



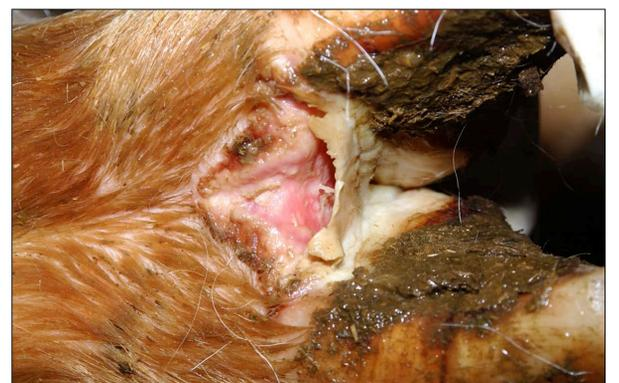

Cow, interdigital space. Large ruptured bulla in the interdigital space



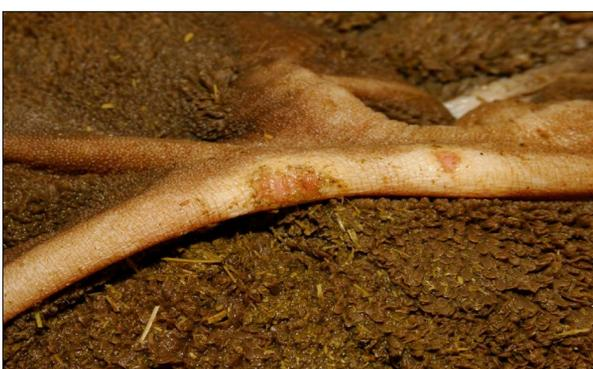

Cow, rumen. Erosions on the rumen pillars



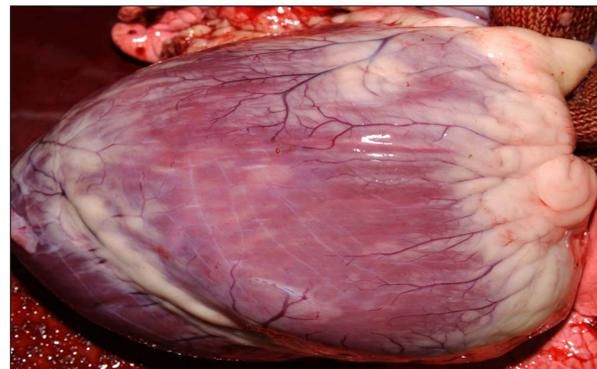

Calf, heart. White striations of epicardial surface



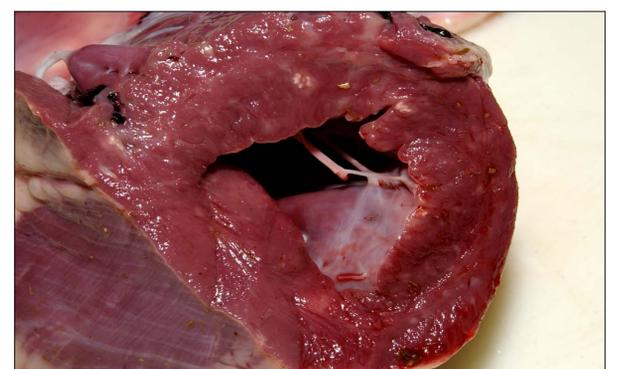

Cow, heart. ventricular wall. Multifocal myocardial degeneration and necrosis

Foot and Mouth Disease Swine / Sheep

Swine



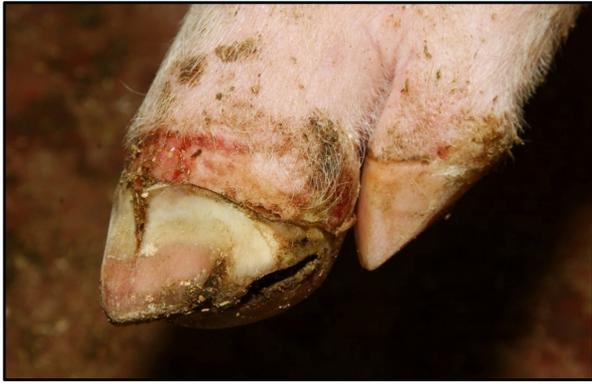

Swine, foot. Inflammation of coronary band, some re-epithelialization of ruptured vesicles with initial separation of claw



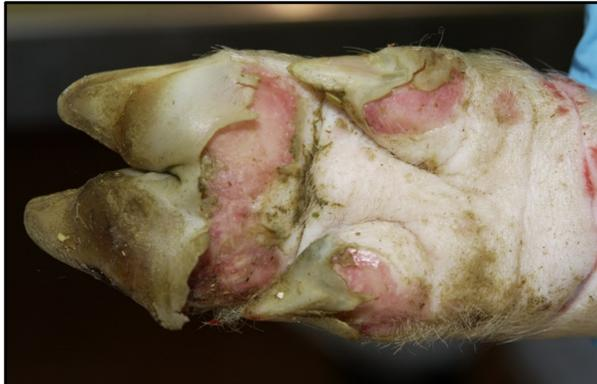

Swine, foot. Hooves at the sole of both claws have separated from underlying epithelium



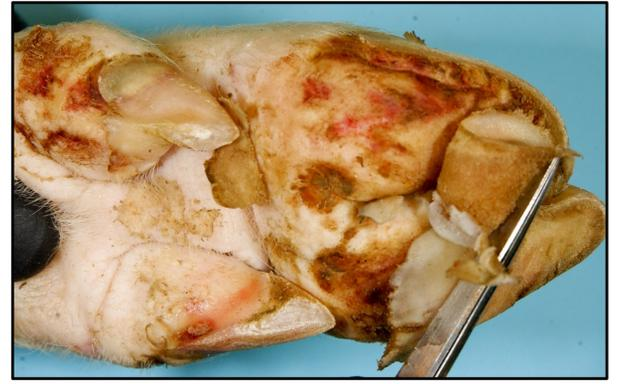

Swine, foot. Hooves at the sole of both claws can easily be separated from underlying epithelium



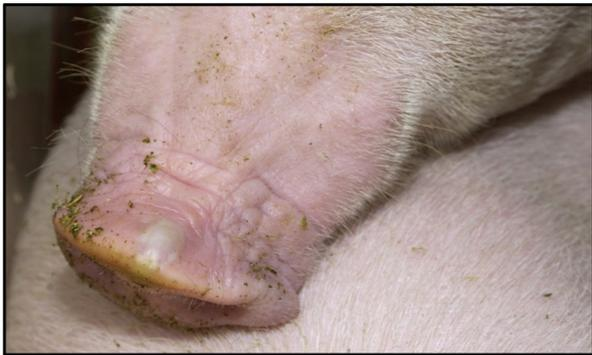

Swine, snout. Single intact vesicle on the dorsal snout

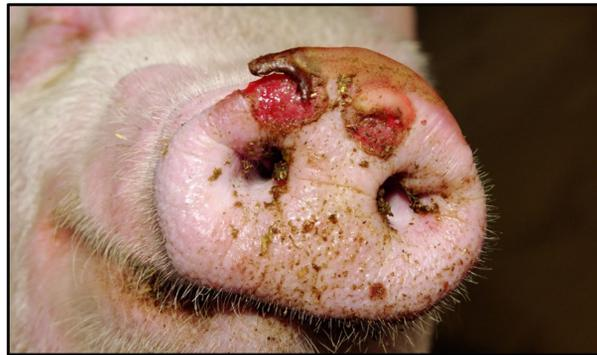

Swine, snout. Ruptured bulla revealing the underlying eroded epithelium.

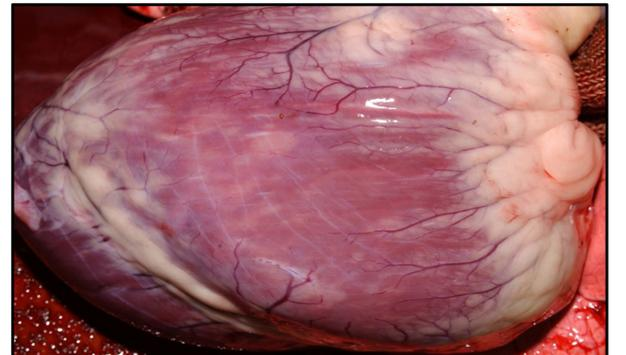

Piglet, heart. Right-side severe multifocal myocardial necrosis; gray mottled streaks deep in the myocardium, not to be confused with fat or lymphatics that are fine lines across the muscle fibers.

Sheep



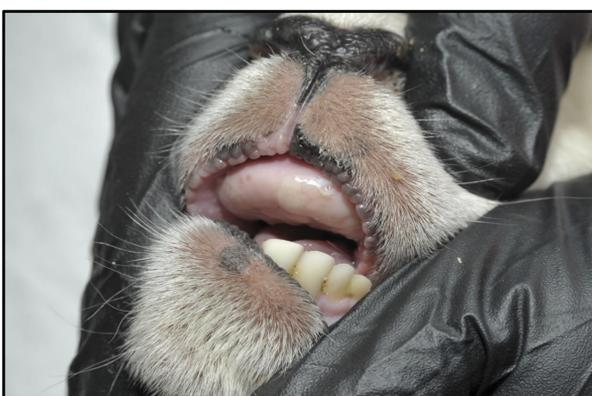

Sheep, dental pad. Small blanched area which often evolve into vesicle



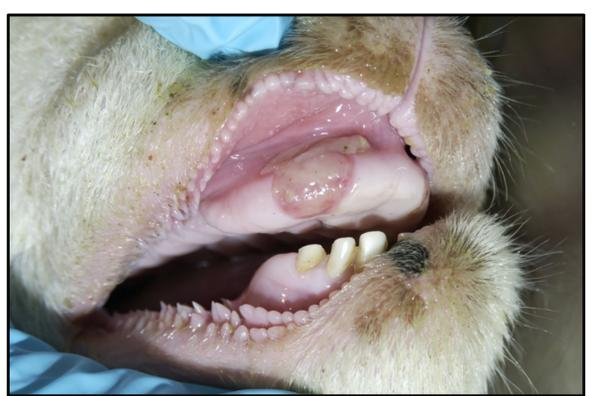

Sheep, dental pad. Erosion with a flap of necrotic epithelium



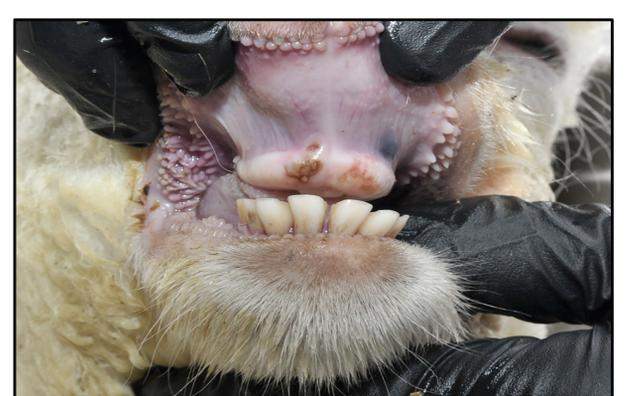

Sheep, dental pad. Advanced re-epithelialization of ruptured vesicle on dental pad



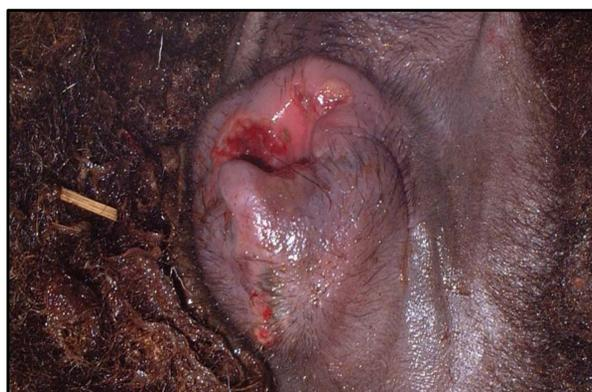

Sheep; vulva. Multiple erosions at the mucocutaneous junction of the vulva



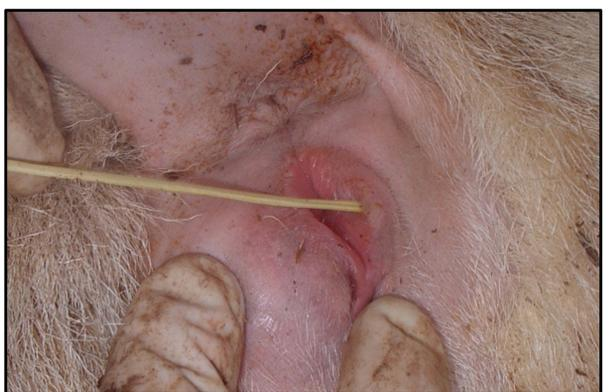

Sheep; vulva. Piece of straw is pointing to a single vesicle at the mucocutaneous junction of the vulva



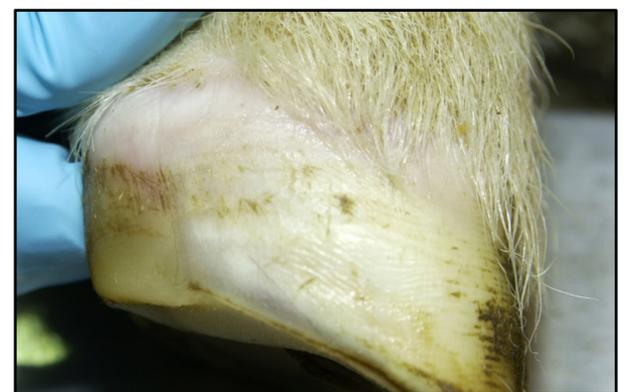

Sheep, coronary band. Blanching along the coronary band with vesicular fluid present